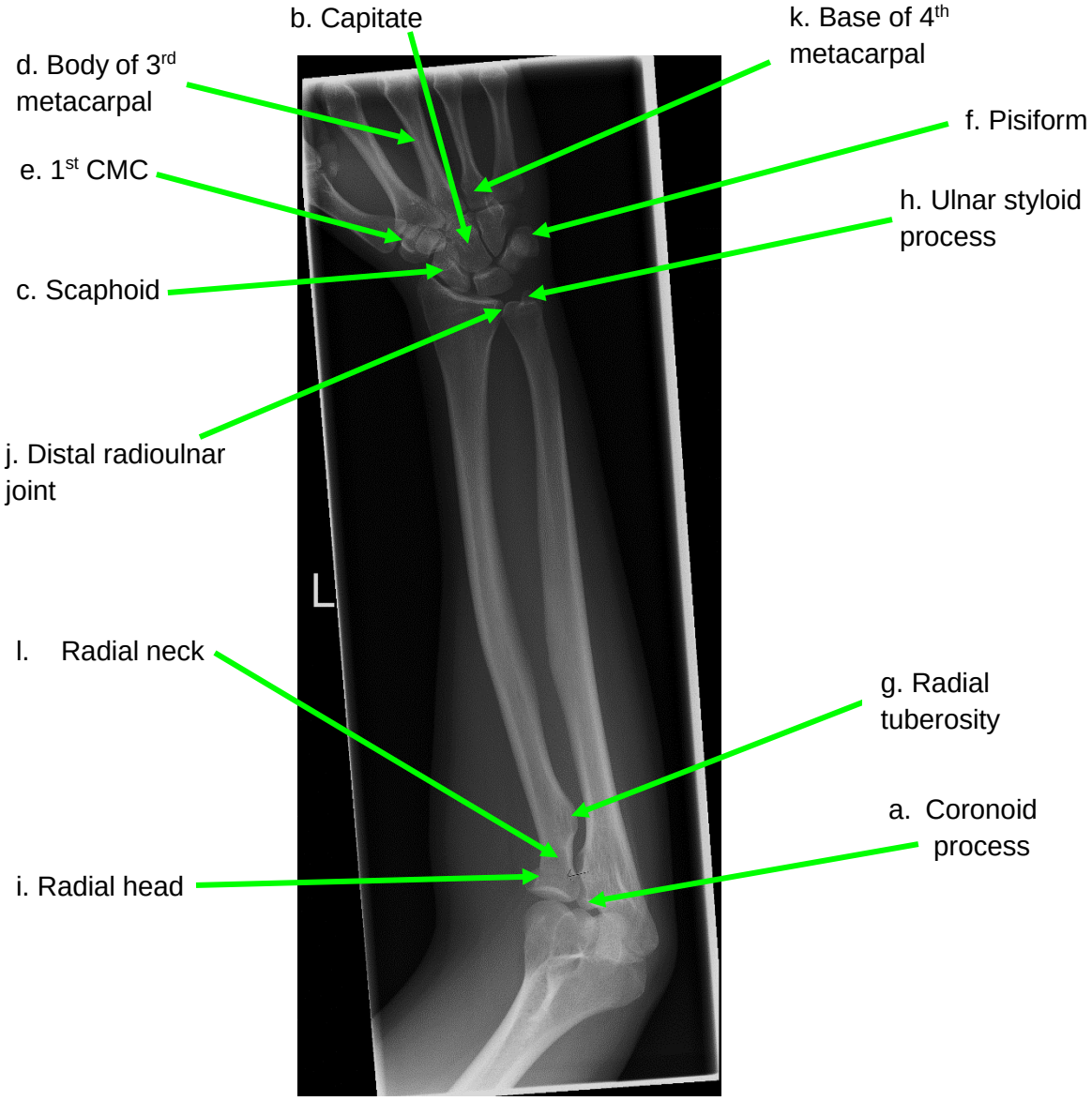
Labelling Questions

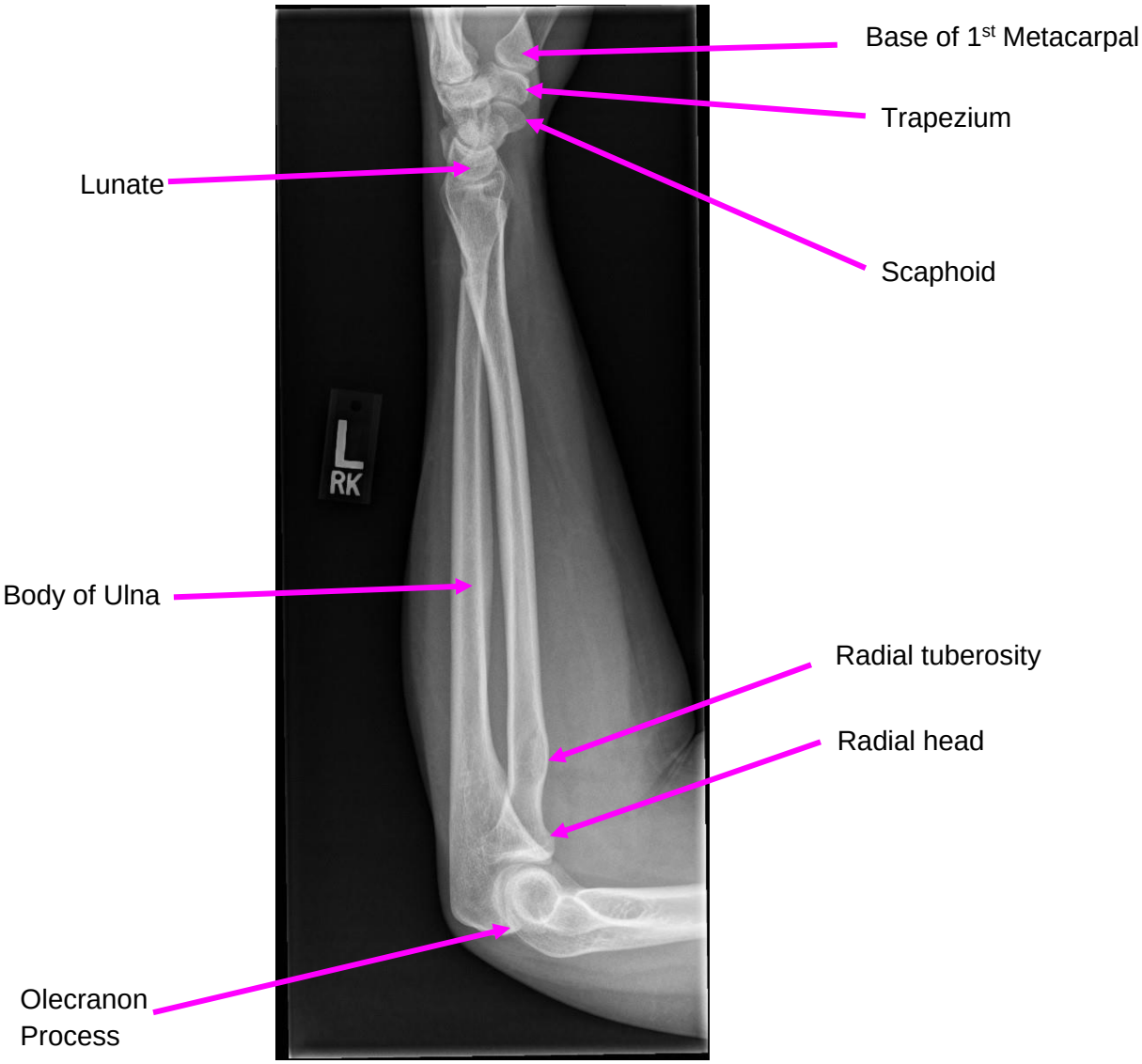
Module 2

1. Match the anatomy listed to the anatomy seen in the radiograph:



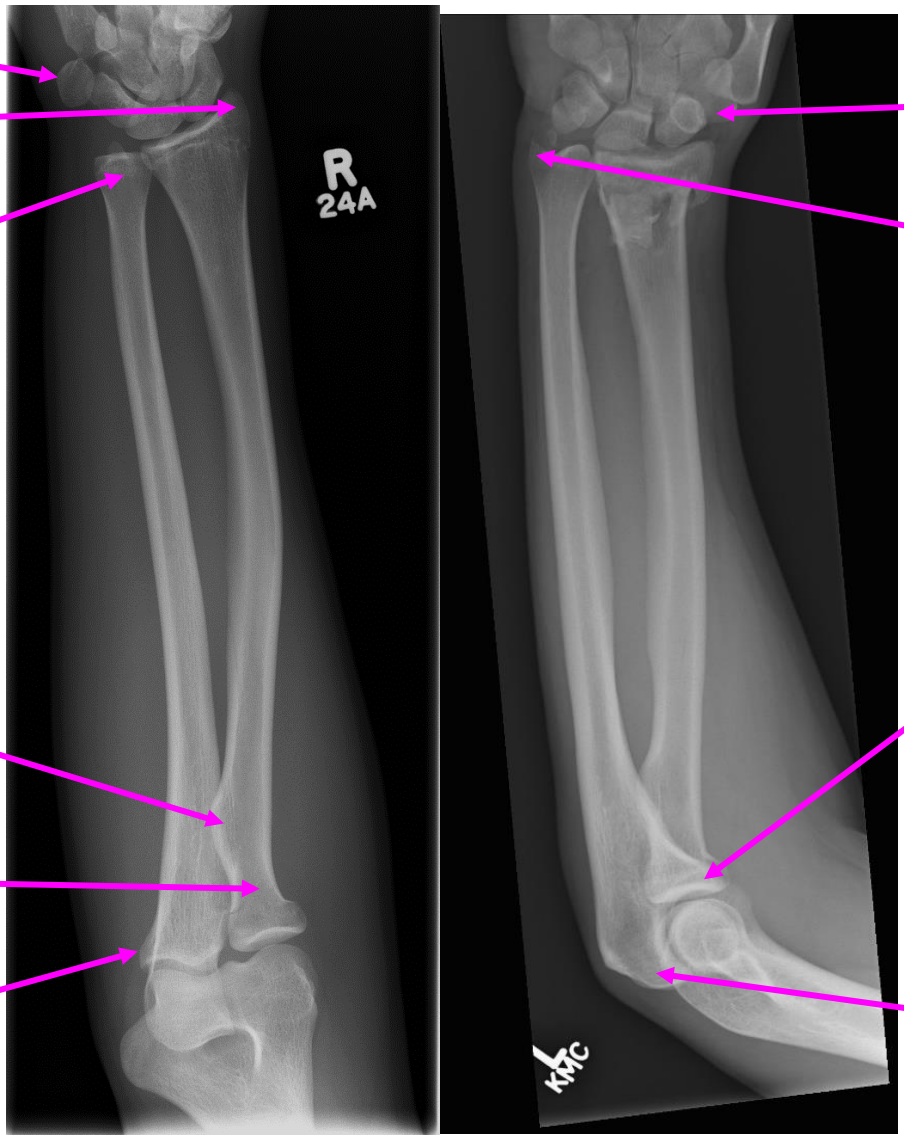
©Edenbrook College

2. Label the anatomy seen in the radiograph:



© Edenbrook College

3. Label the anatomy seen in the radiographs:



Pisiform

Radial styloid

Ulnar head

Radial tuberosity

Radial neck

Coronoid tubercle

Trapezium

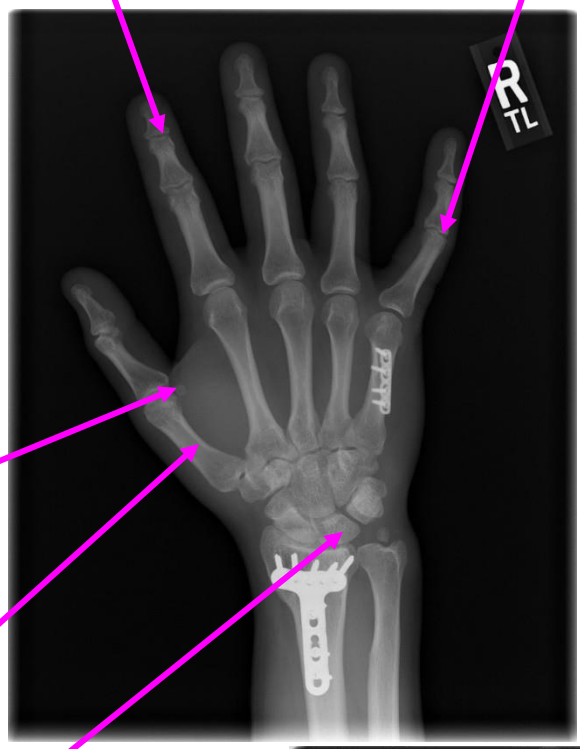
Ulnar styloid process

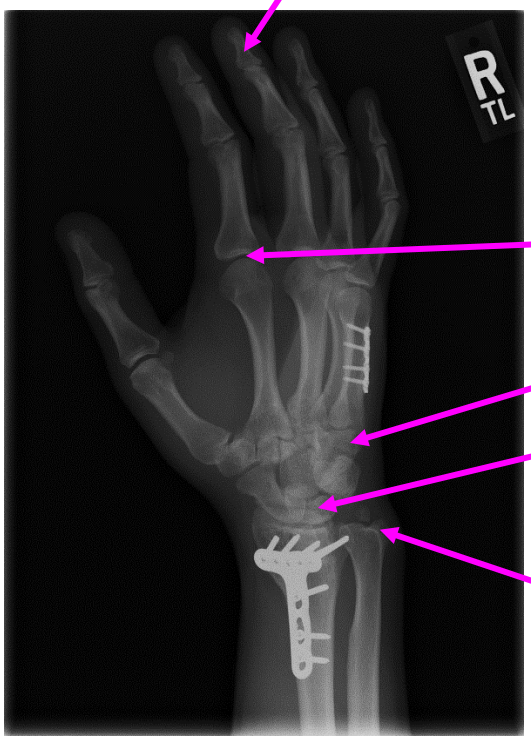
Coronoid Process

Olecranon Process

© Edenbrook College

4. Label the anatomy seen in the radiographs:







© Edenbrook College