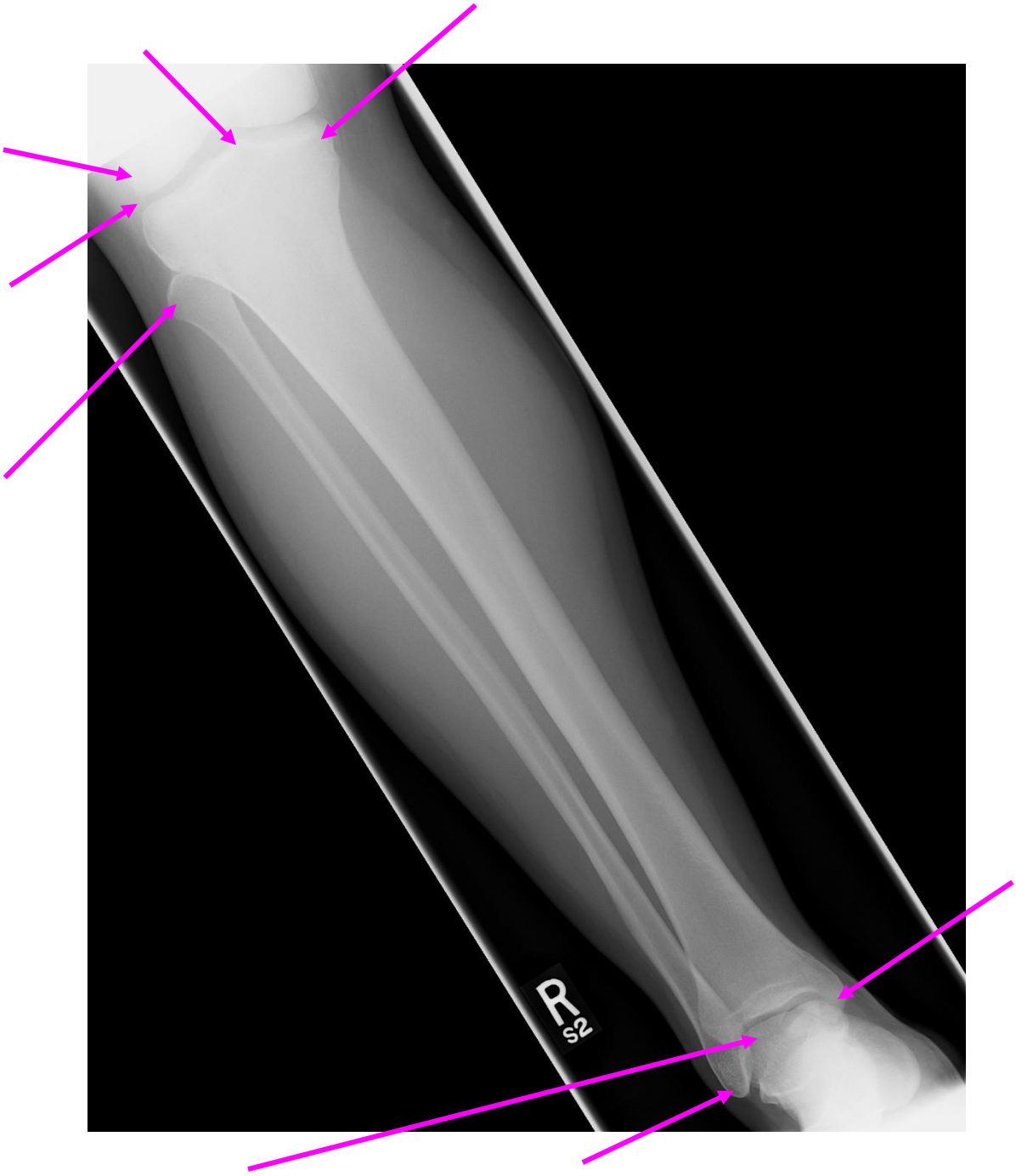
Labelling Questions

Module 10

1. Label the anatomy seen in the radiograph:



2. Match the anatomy listed to the anatomy seen in the radiograph:



a. Anterior tubercle

b. Body of fibula

c. Talus

d. Tibiotalar joint

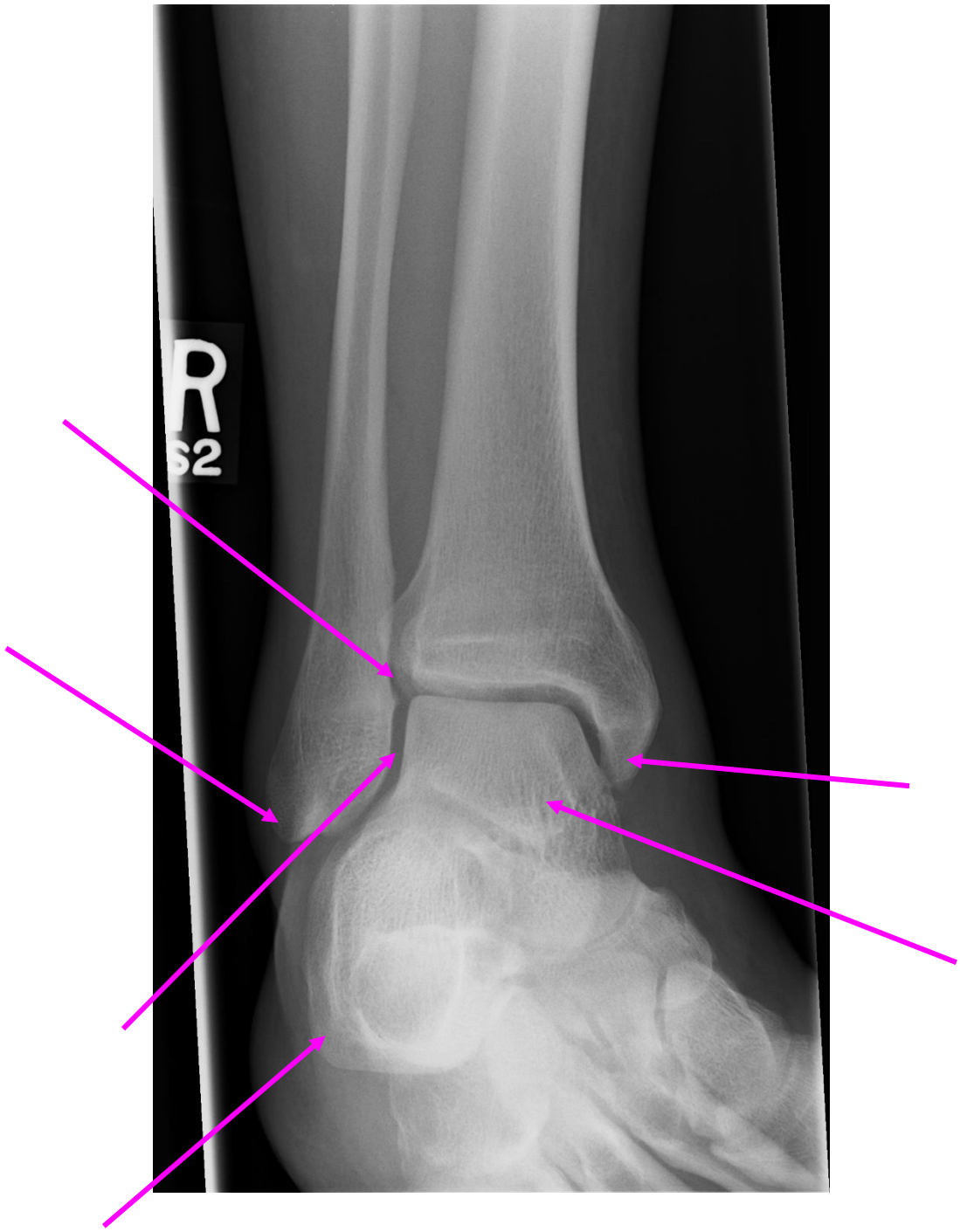
e. Lateral malleoli

f. Navicular

g. Calcaneus

h. Sinus tarsi

3. Label the anatomy seen in the radiograph:



4. Match the anatomy listed to the anatomy seen in the radiograph:



a. Base of patella

b. Medial femoral condyle

c. Neck of fibula

d. Talus

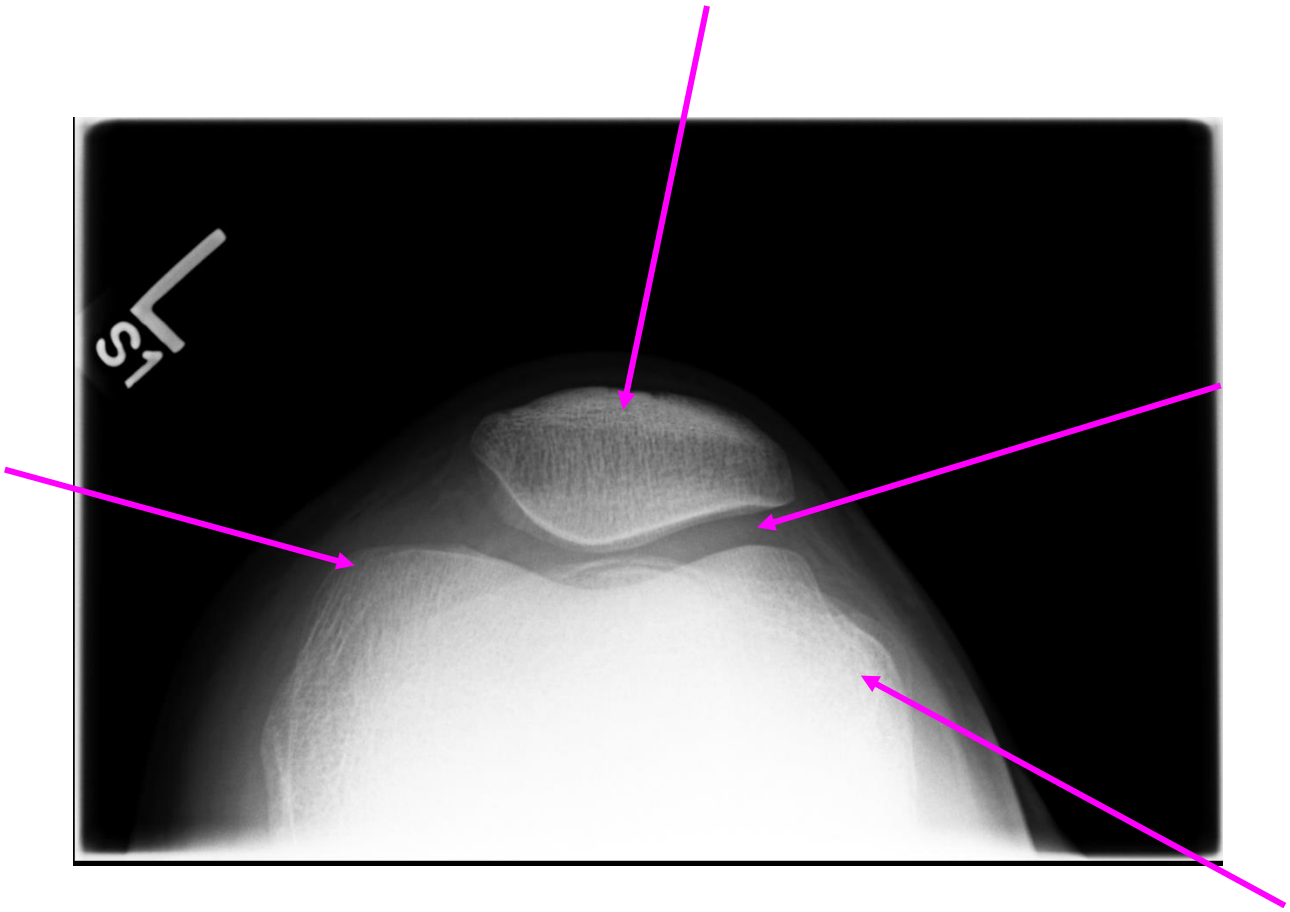
e. Calcaneus

f. Lateral malleolus

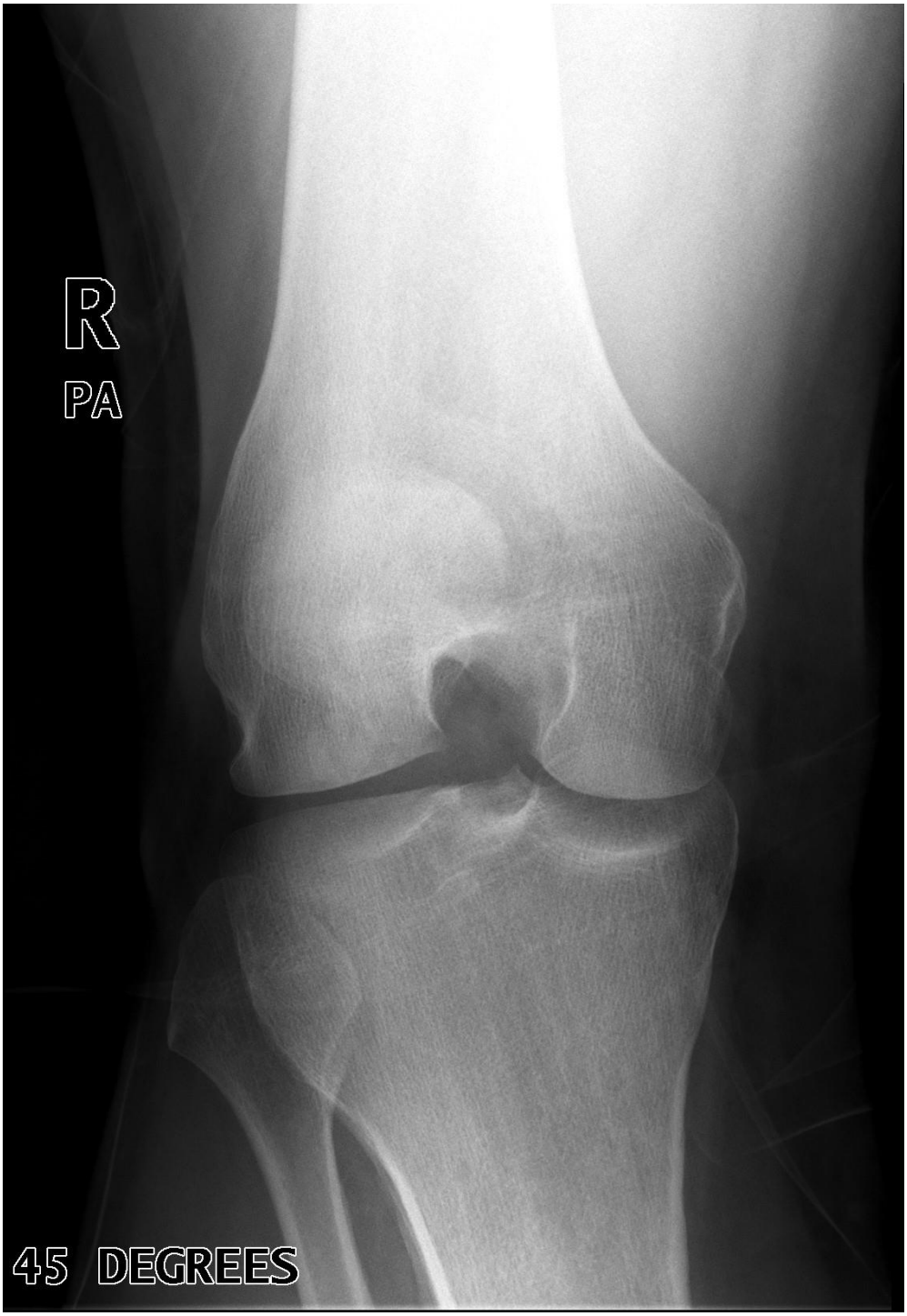
g. Tibial tuberosity

h. Tibial plateau

5. Label the anatomy seen in the radiograph:



6. Match the anatomy listed to the anatomy seen in the radiograph:



i. Neck of fibula

j. Medial femoral condyle

k. Base of patella

l. Intercondylar fossa

m. Intercondyloid eminence