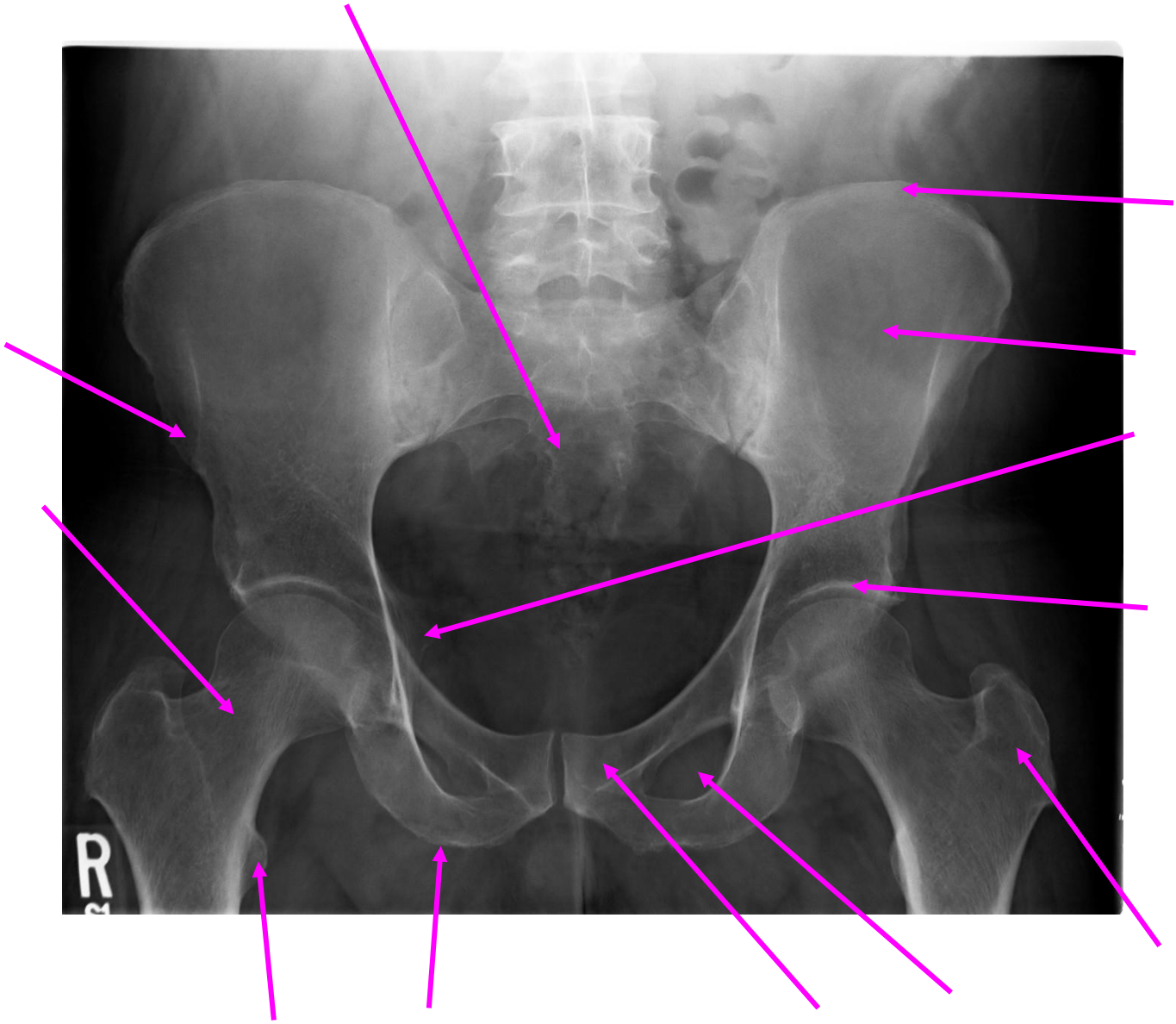
Labelling Questions

Module 12: Review

1. Label the anatomy seen in the radiograph:



2. Match the anatomy listed to the anatomy seen in the radiograph:



a. Posterior inferior iliac spine

b. Acetabulum

c. Ischial spine

d. Superior ramus

e. Body of pubis

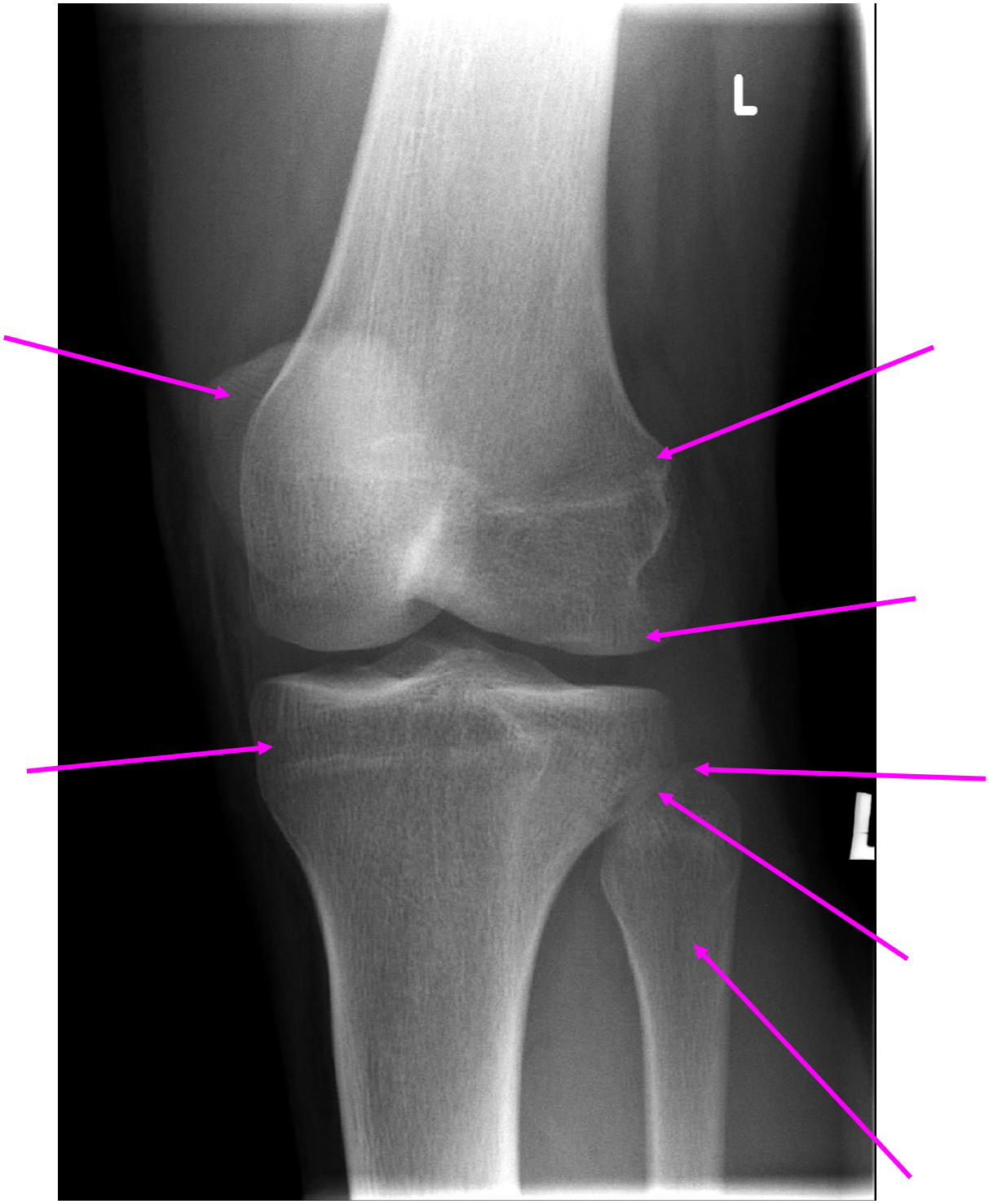
f. ASIS

g. Femoral head

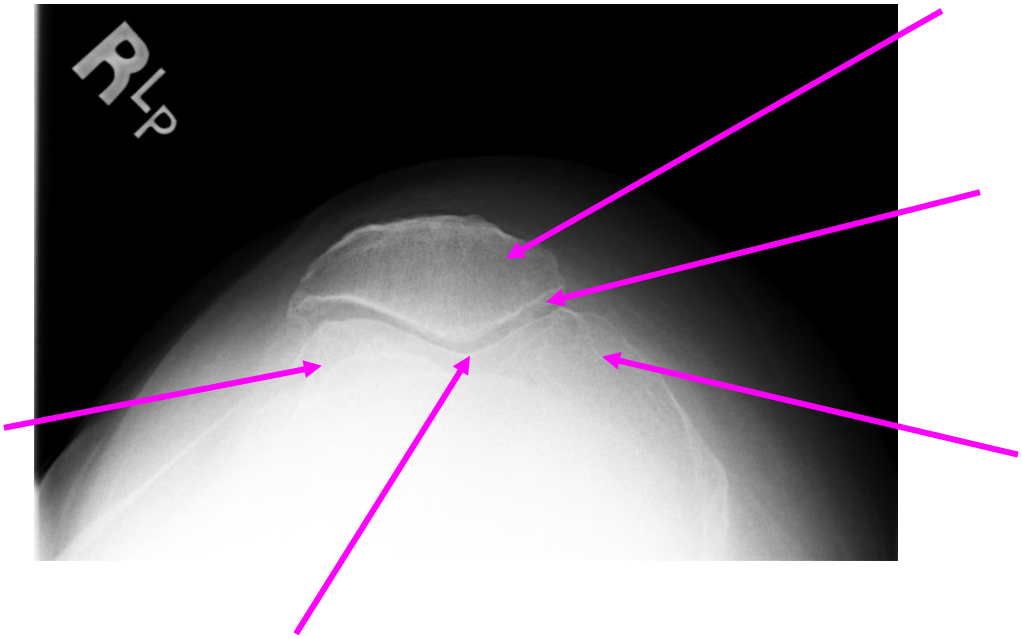
h. Lesser trochanter

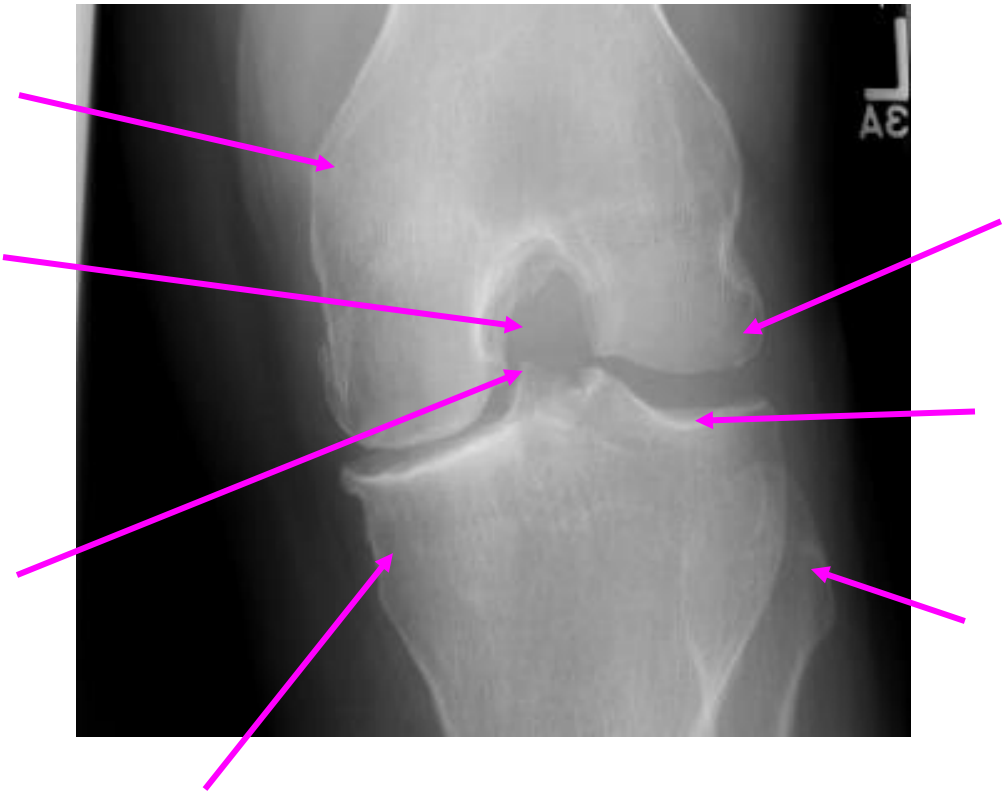
i. Inferior ramus

3. Label the anatomy seen in the radiograph:



4. Label the anatomy seen in the radiographs:





5. Match the anatomy listed to the anatomy seen in the radiograph:

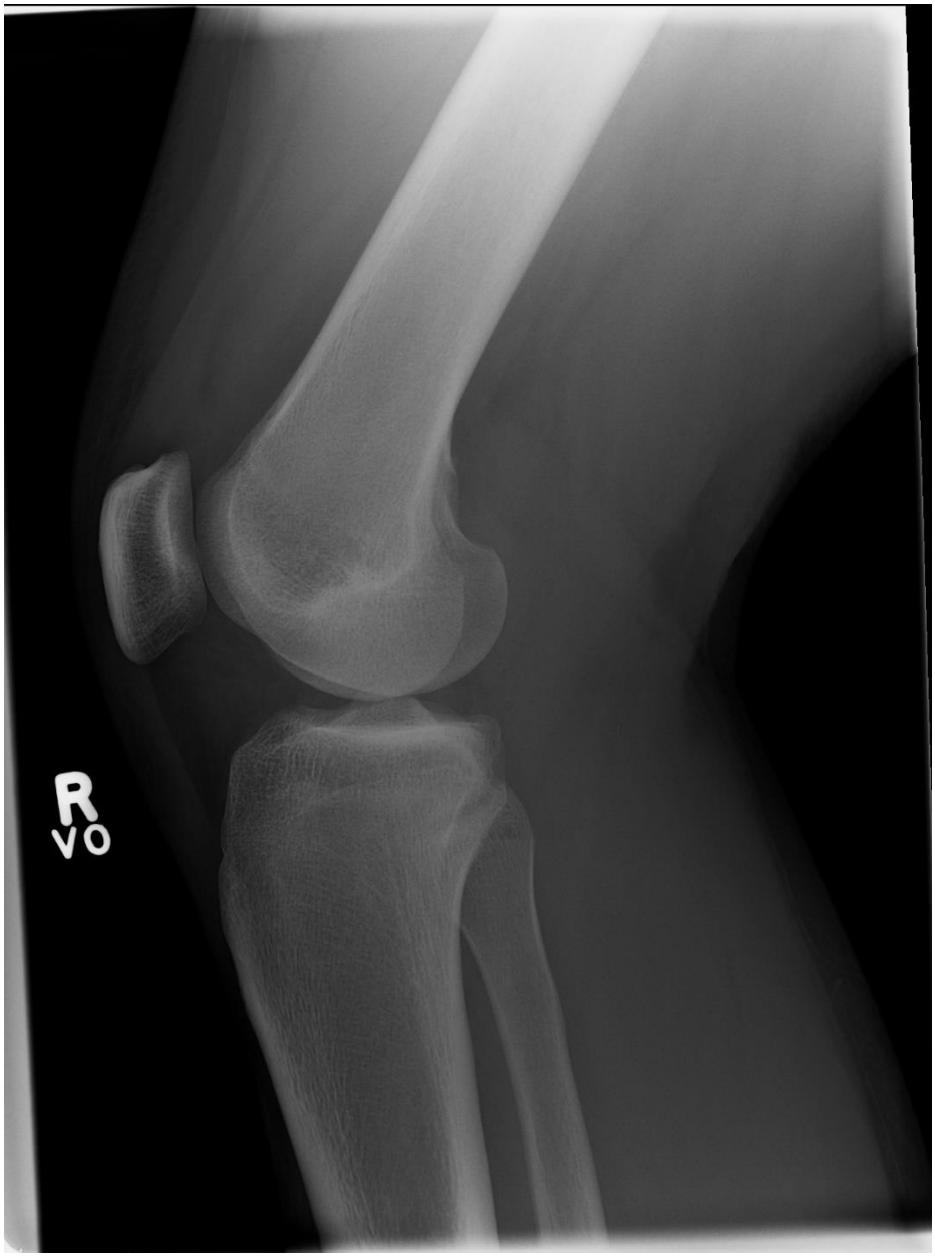
a. Patellofemoral joint

b. Tibial tuberosity

c. Tibial plateau

d. Apex of patella

e. Base of patella



f. Intercondylar eminence

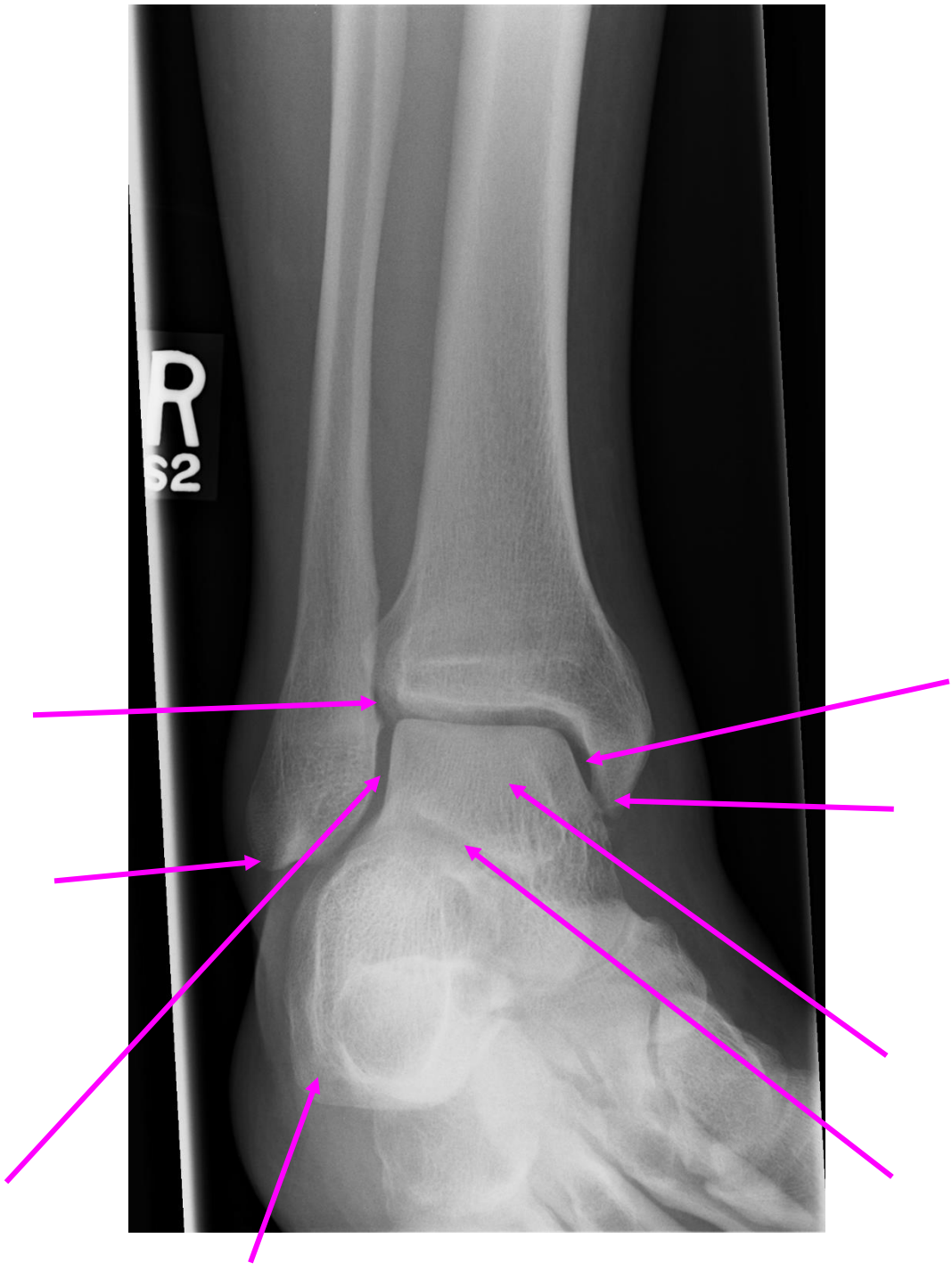
g. Neck of fibula

h. Lateral femoral condyle

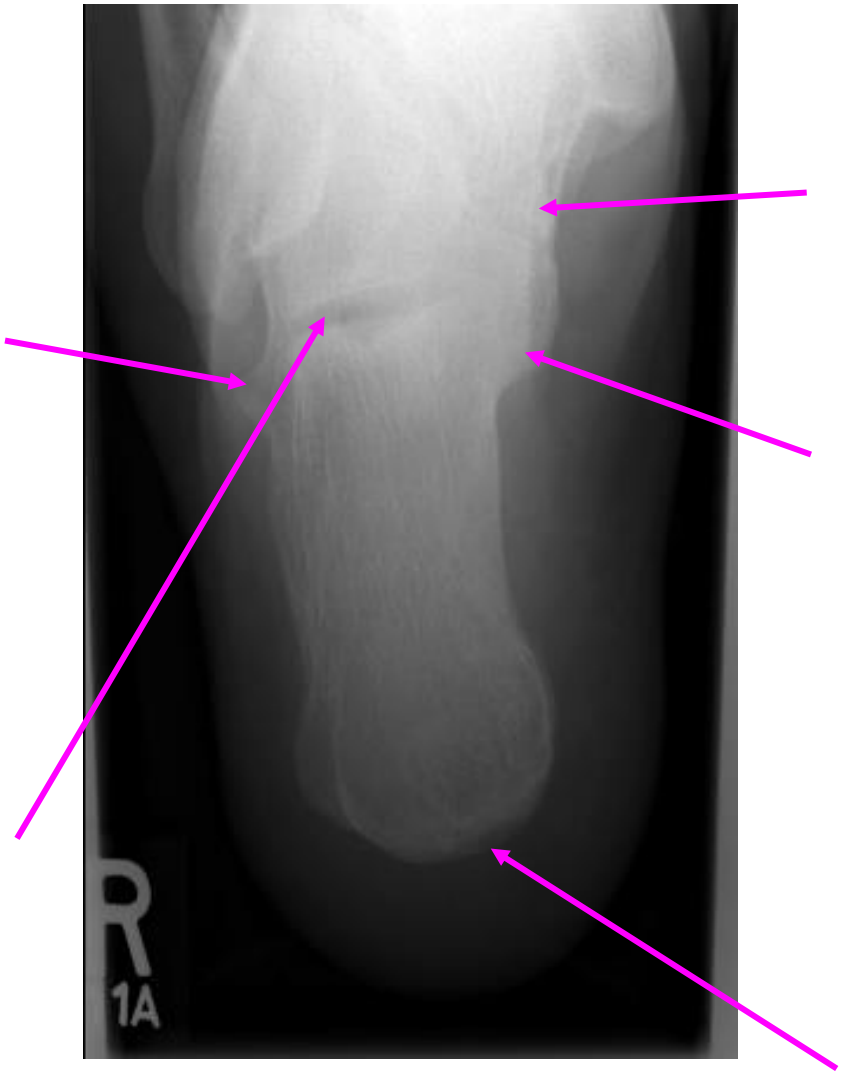
i. Femoral epicondyles

j. Adductor tubercle

6. Label the anatomy seen in the radiograph:



7. Label the anatomy seen in the radiograph:



8. Match the anatomy listed to the anatomy seen in the radiograph:



a. Lateral malleolus
b. Talar domes
c. Navicular
d. Cuboid
e. 1st distal phalanx
f. Metatarsal heads
g. Tuberosity of 5th metatarsal
h. Sinus tarsi
i. Sesamoid

9. Label the anatomy seen in the radiograph:

