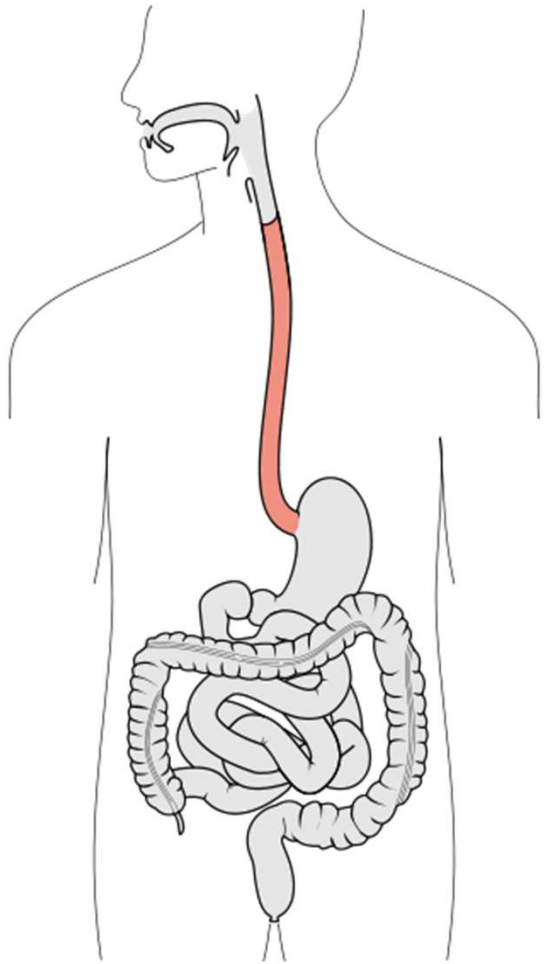
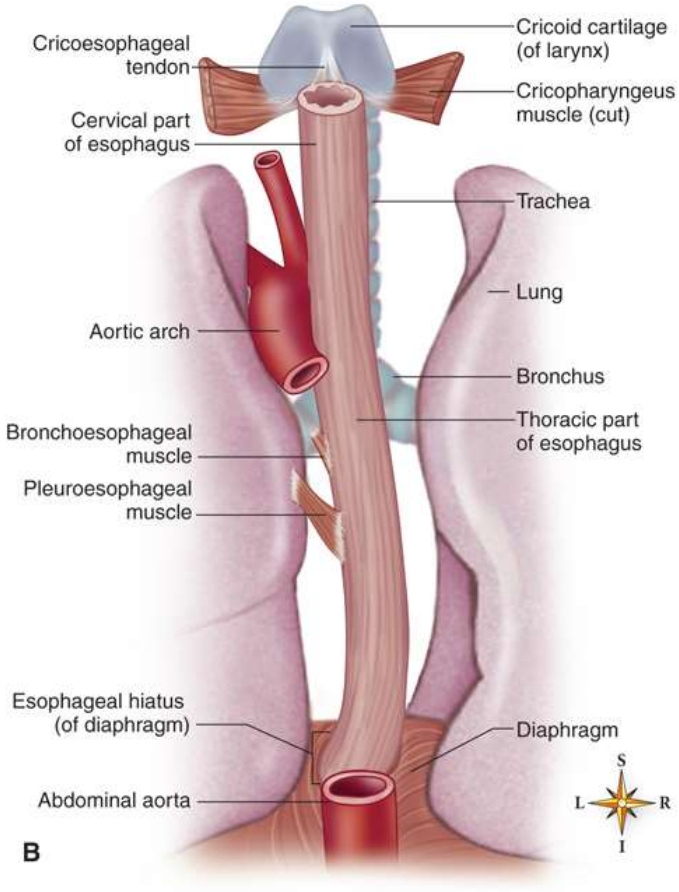
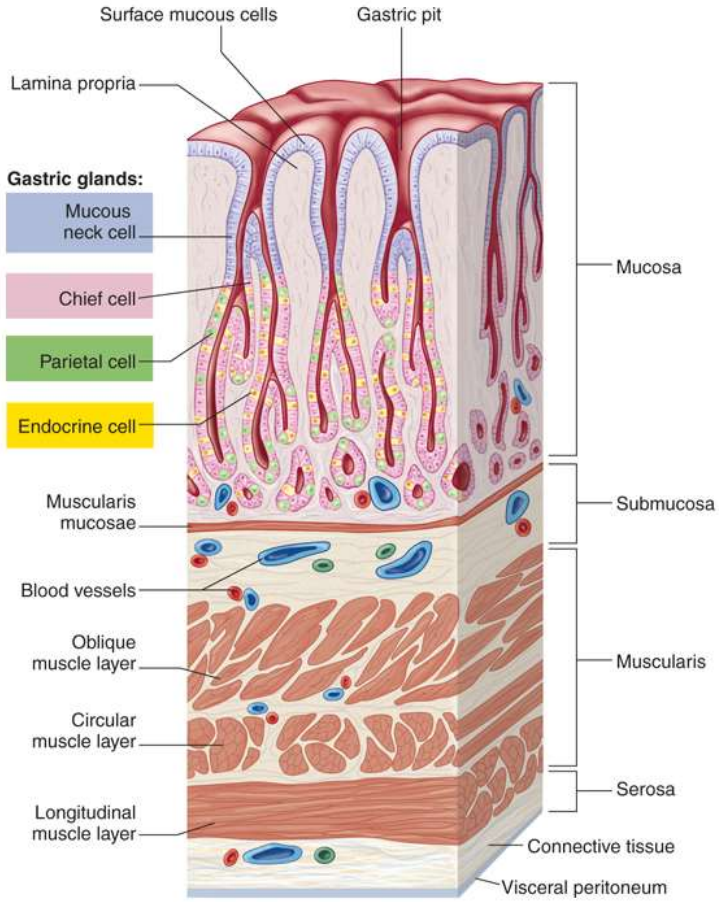
Additional Upper GI Images





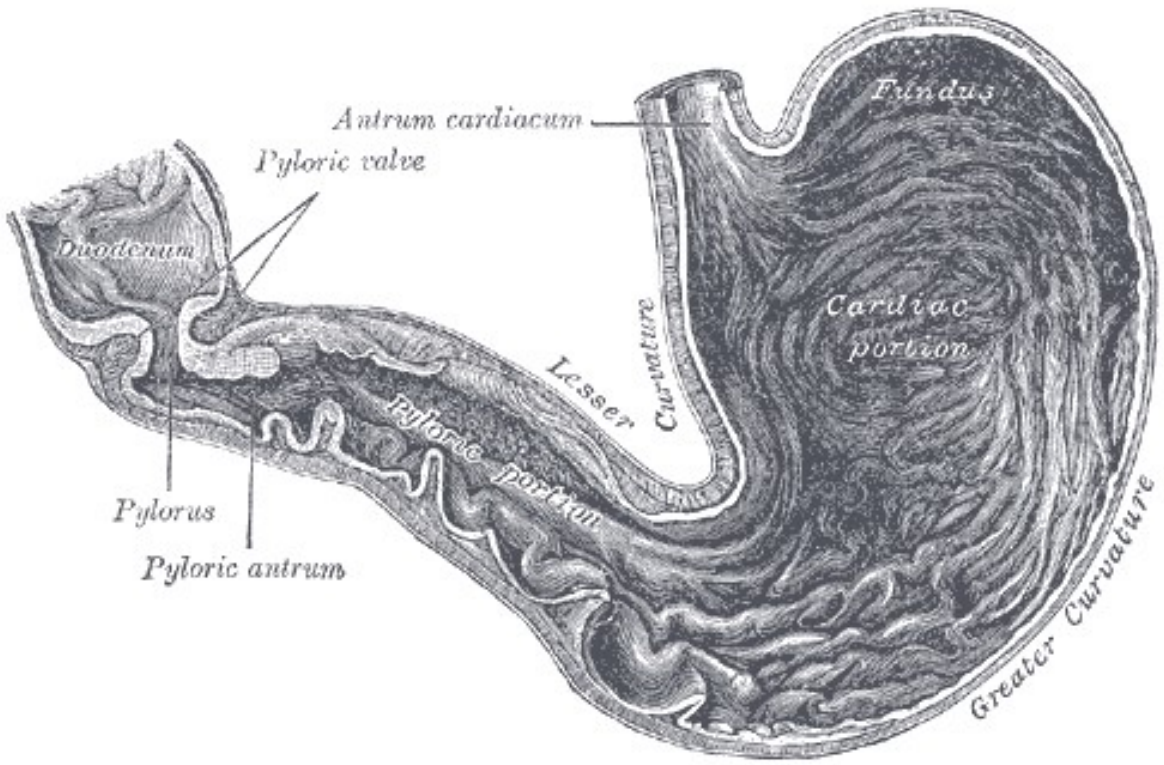
From Stevens A, Lowe J: *Human histology,* ed 3, Philadelphia, Mosby, 2005.

From Stevens A, Lowe J: *Human histology,* ed 3, Philadelphia, Mosby, 2005.



Copyright © 2019 by Elsevier Inc. All rights reserved.

Patton: Anatomy & Physiology, 10th Edition


Antrum cardiacum
Pyloric valve
Duodenum
Fundus
Cardiac portion
Lesser Curvature
Pyloric portion
Pylorus
Pyloric antrum
Greater Curvature