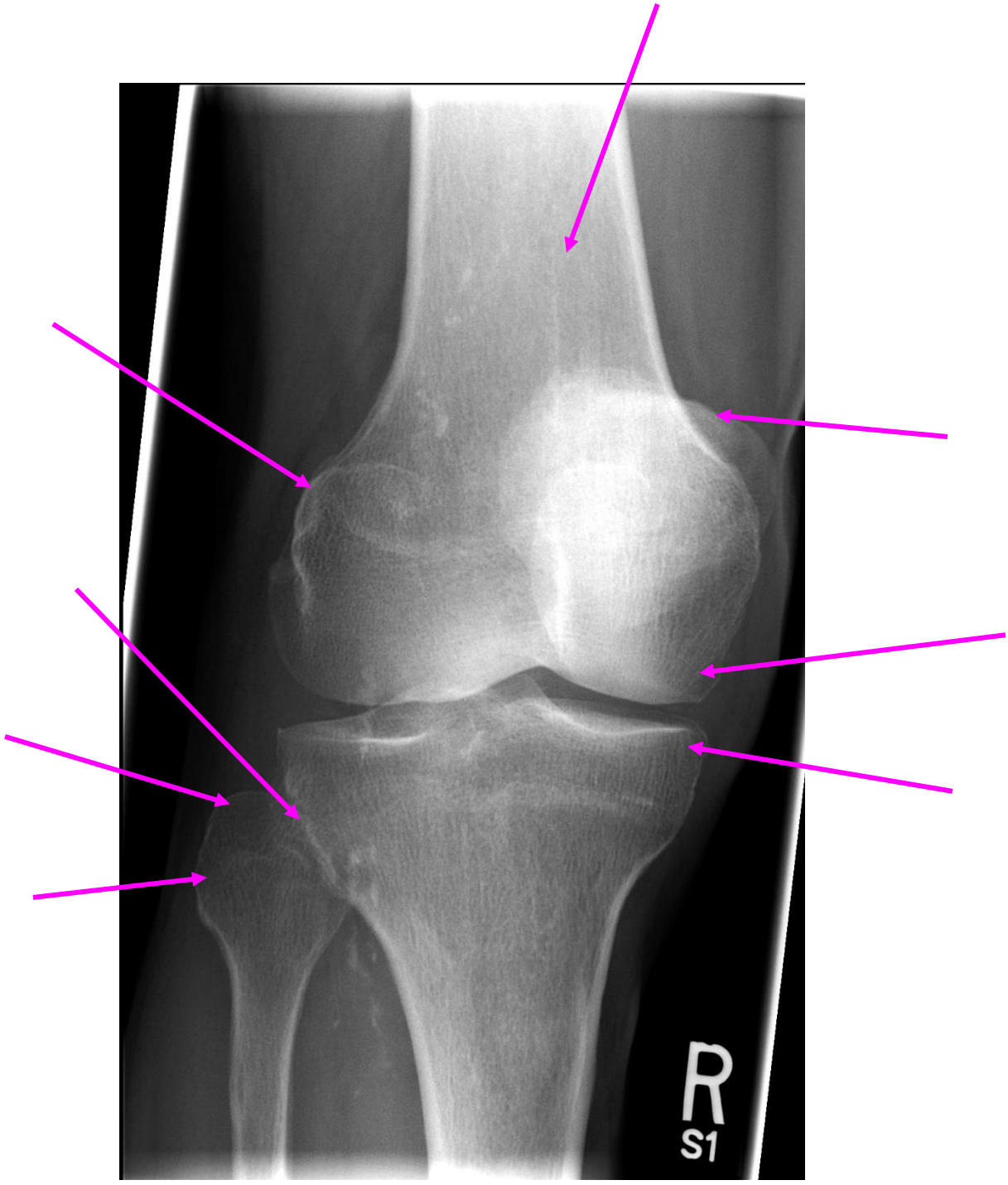
Labelling Questions

Module 9

1. Label the anatomy seen in the radiograph:



2. Match the anatomy listed to the anatomy seen in the radiograph:

a. Apex of patella

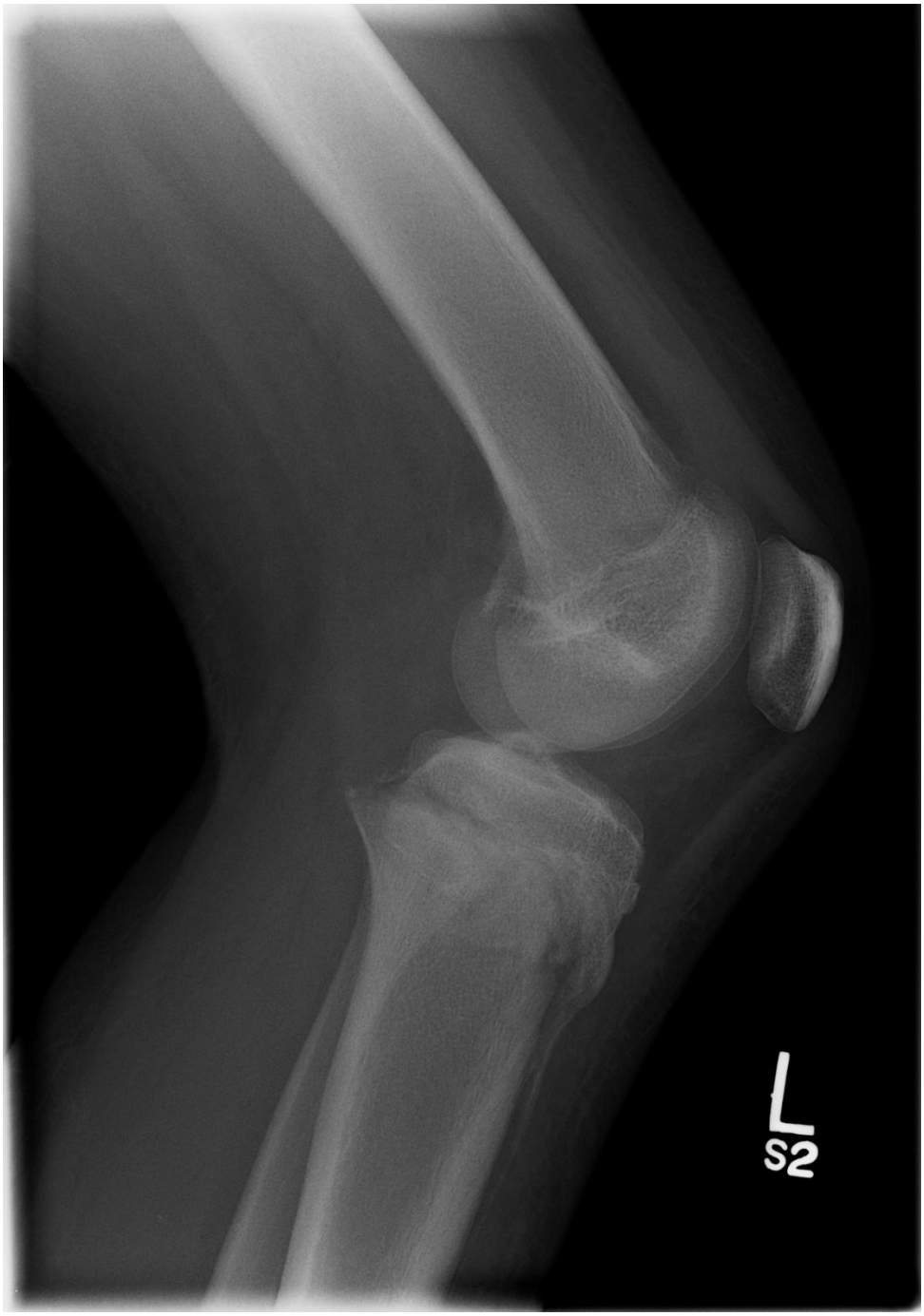
b. Lateral femoral condyle

c. Abductor tubercle

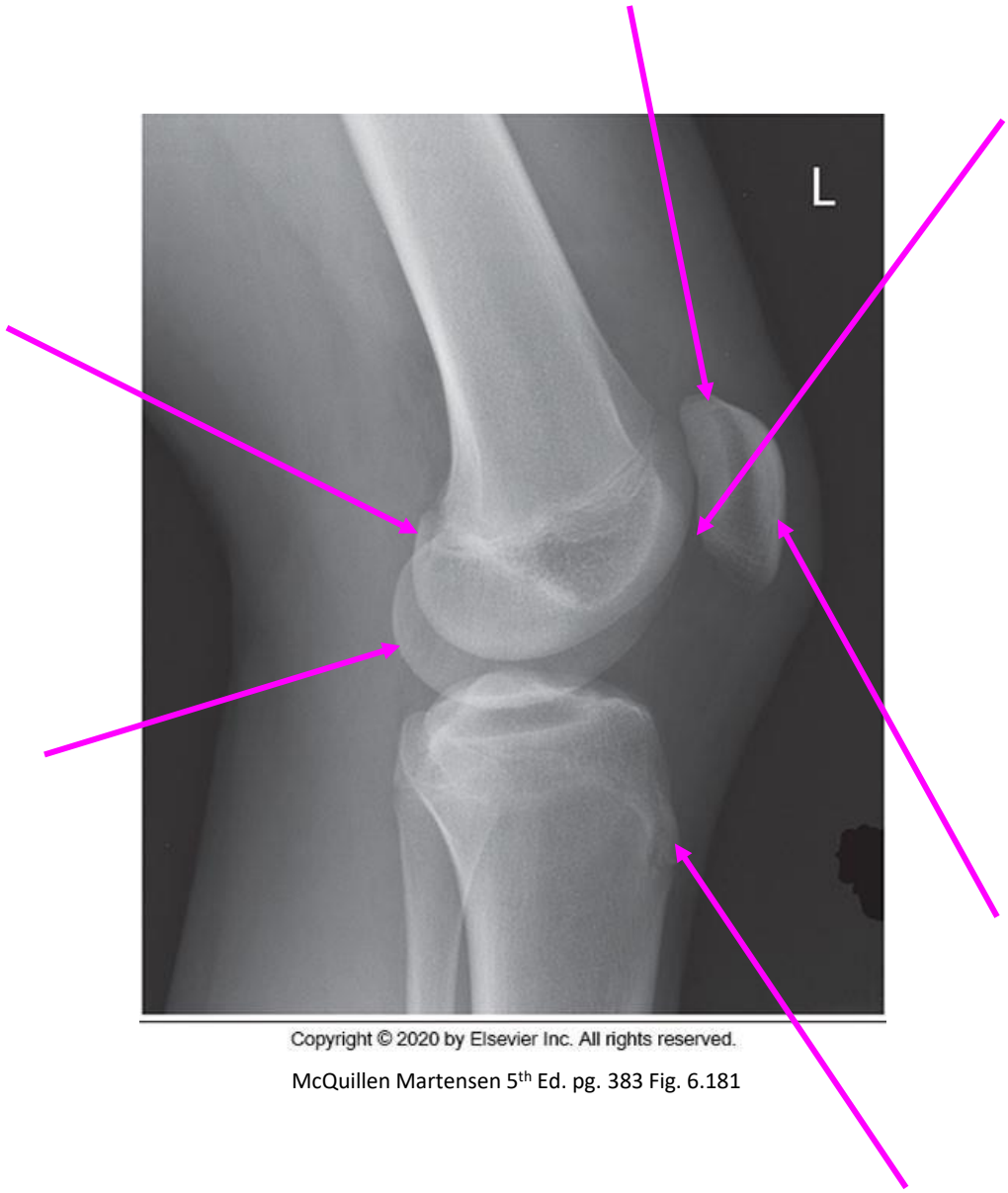
d. Tibial tuberosity

e. Body of fibula

f. Tibial plateau



3. Label the anatomy seen in the radiograph:



Copyright © 2020 by Elsevier Inc. All rights reserved.

McQuillen Martensen 5th Ed. pg. 383 Fig. 6.181

4. Match the anatomy listed to the anatomy seen in the radiograph:

a. Apex of fibula

b. Tibial tuberosity

c. Adductor tubercle

d. Base of patella

e. Neck of fibula

f. Surgical “hardware” over the medial femoral condyle



Copyright © 2020 by Elsevier Inc. All rights reserved.

McQuillen Martensen 5th Ed. pg. 387 Fig. 6.193