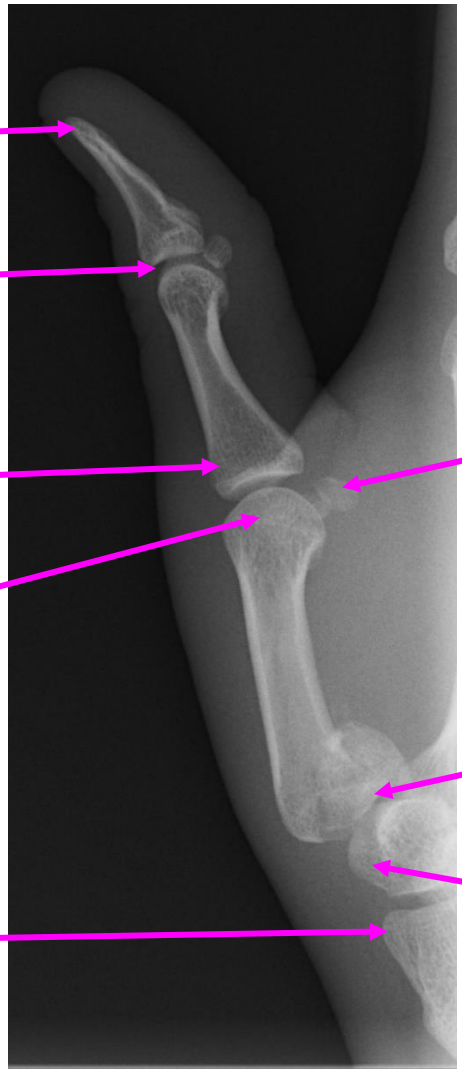
Labelling Questions

Module 5: Review

1. Label the anatomy seen in the radiograph:



SAIT imaging library

2. Match the anatomy listed to the anatomy seen in the radiograph:



d. 2nd DIP

f. 3rd Middle phalanx

i. 3rd PIP

a. 5th Metacarpal head

h. Base of 5th proximal phalanx

k. Base of 1st proximal phalanx

j. 5th MCP

e. 1st CMC

g. Trapezium

b. Scaphoid

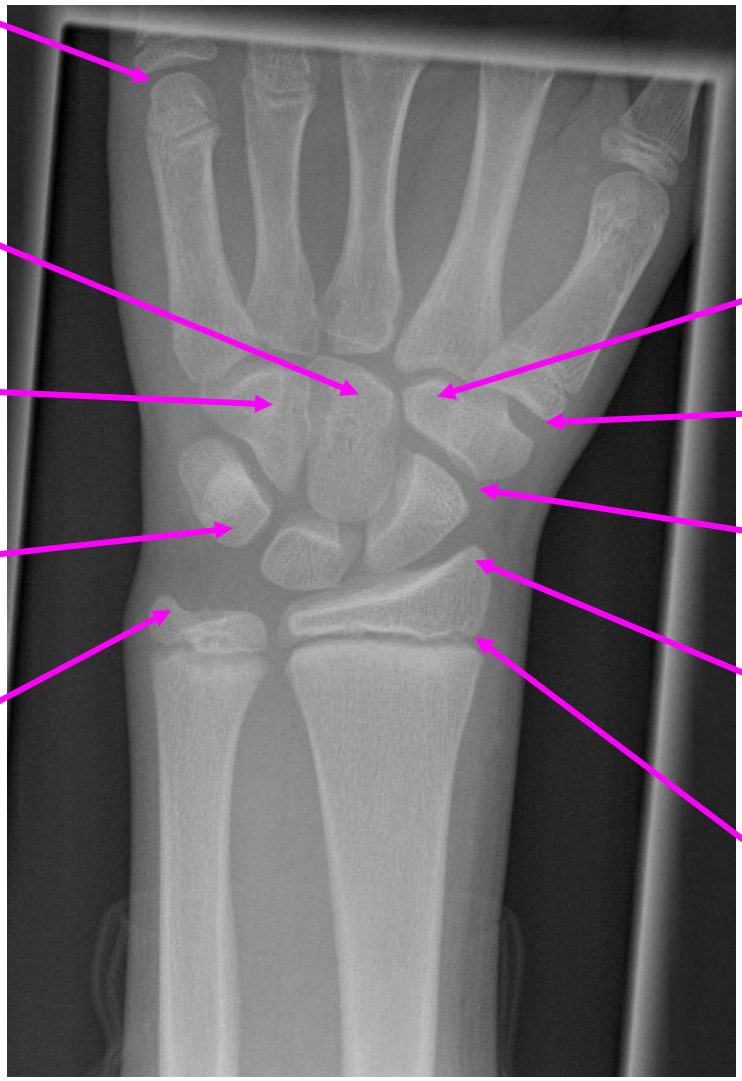
l. Lunate

c. Head of ulna

Copyright © 2020 by Elsevier Inc. All rights reserved.

McQuillen Martensen 5th Ed. pg. 188 Fig. 4.61

3. Label the anatomy seen in the radiograph:



https://radiopaedia.org/cases/normal-wrist-paediatric?lang=gb

4. Match the anatomy listed to the anatomy seen in the radiograph:



k. Hamulus of Hamate

d. Pisiform

g. Ulnar styloid process

l. Body of 3rd Metacarpal

m. Lunate

j. Distal radioulnar joint

c. Radial tuberosity

i. Coronoid Tubercle

a. Proximal radioulnar joint

b. Medial epicondyle

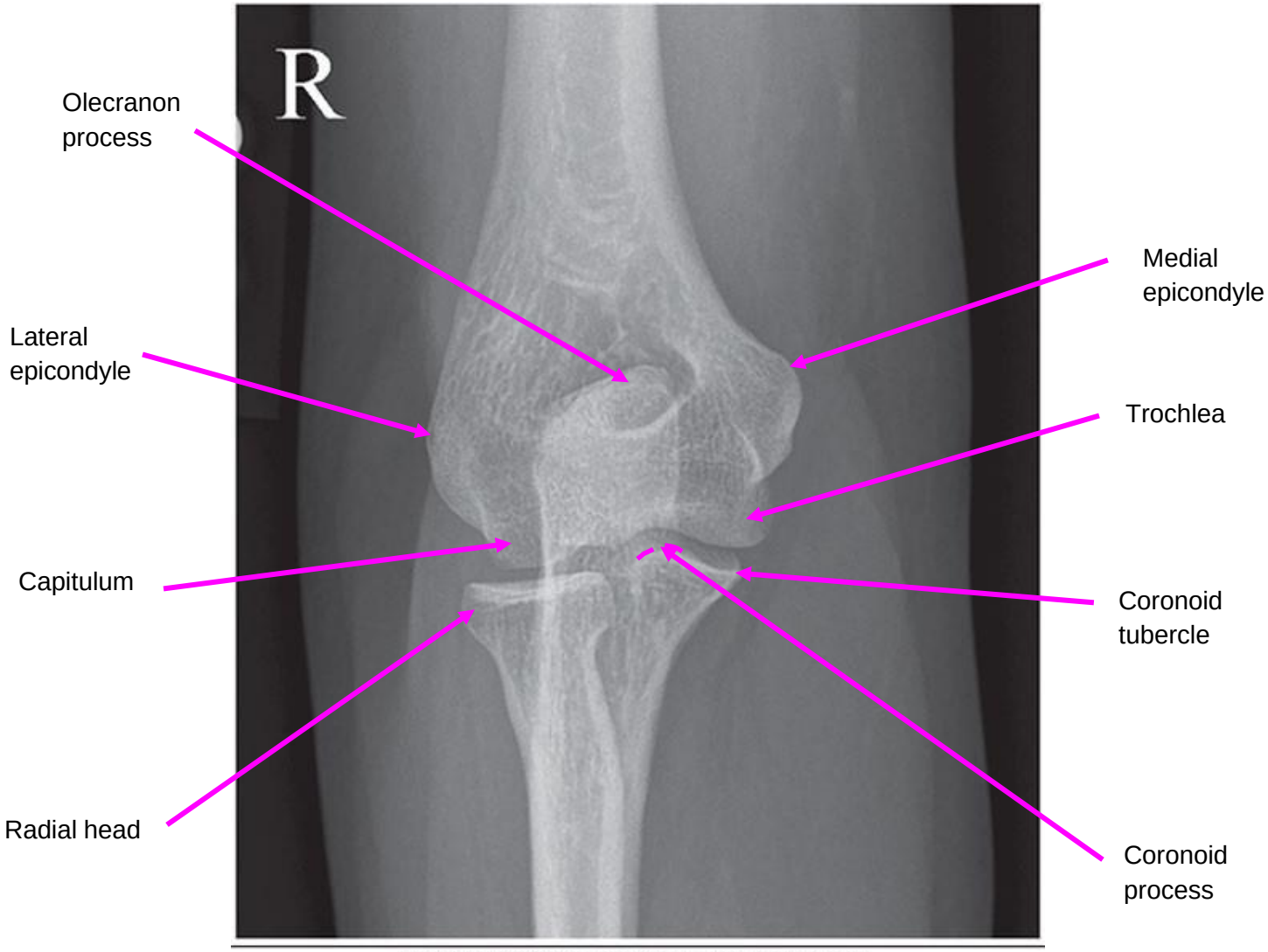
h. Radial neck

e. Capitulum

f. Olecranon fossa

Copyright © 2020 by Elsevier Inc. All rights reserved.
McQuillen Martensen 5th Ed. pg. 219 Fig. 4.134

5. Label the anatomy seen in the radiograph:



Copyright © 2020 by Elsevier Inc. All rights reserved.

McQuillen Martensen 5th Ed. pg. 231 Fig. 4.161

6. Label the anatomy seen in the radiograph:



AC joint

Coracoid process

Costal surface of scapula

Greater tubercle

Surgical neck of proximal humerus

Lateral angle of scapula

Olecranon fossa

Capitulum

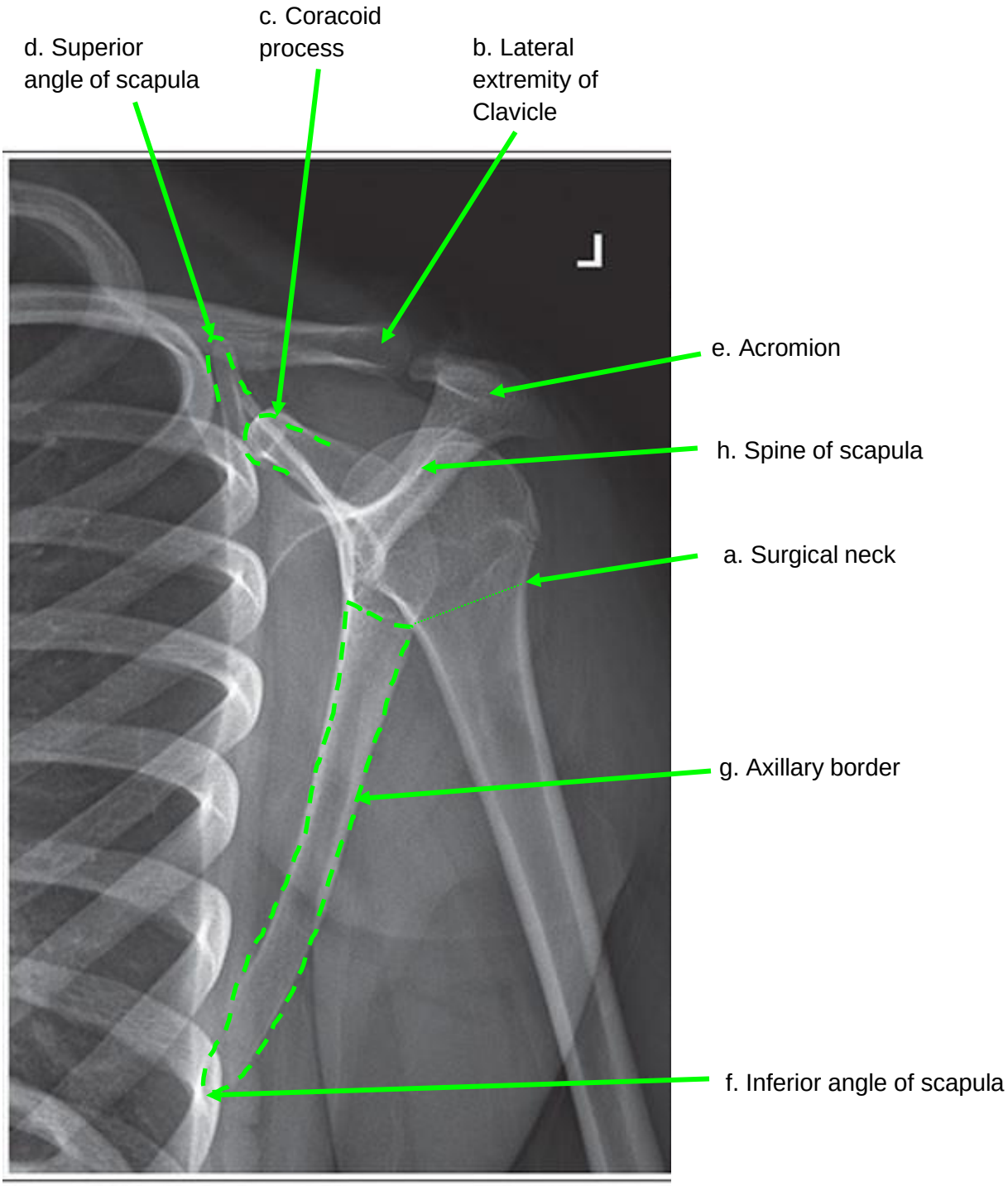
Proximal radioulnar joint

Radial tuberosity

Copyright © 2020 by Elsevier Inc. All rights reserved.

McQuillen Martensen 5th Ed. pg. 247 Fig. 4.199

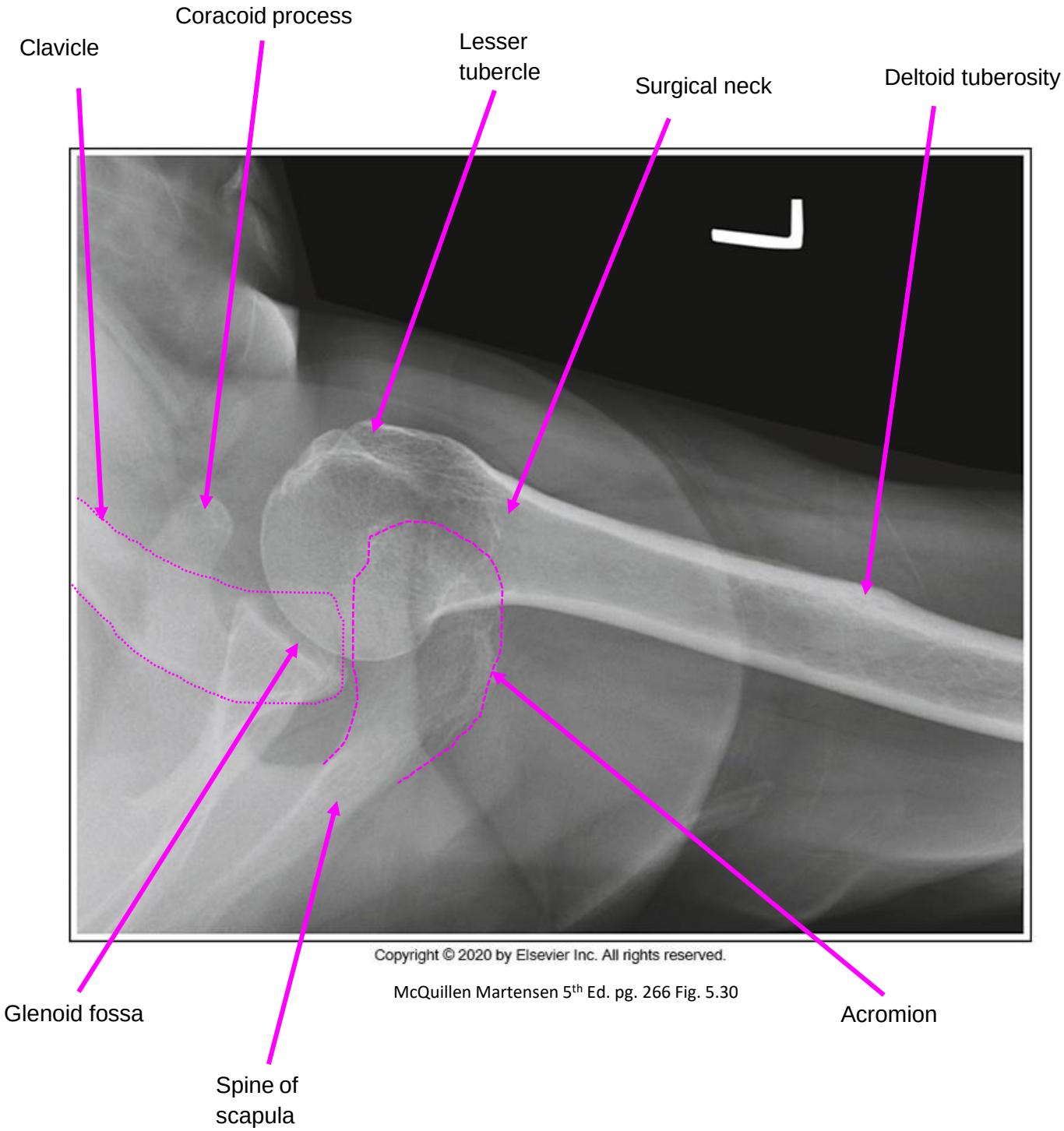
7. Match the anatomy listed to the anatomy seen in the radiograph:



Copyright © 2020 by Elsevier Inc. All rights reserved.

McQuillen Martensen 5th Ed. pg. 274 Fig. 5.51

8. Label the anatomy seen in the radiograph:

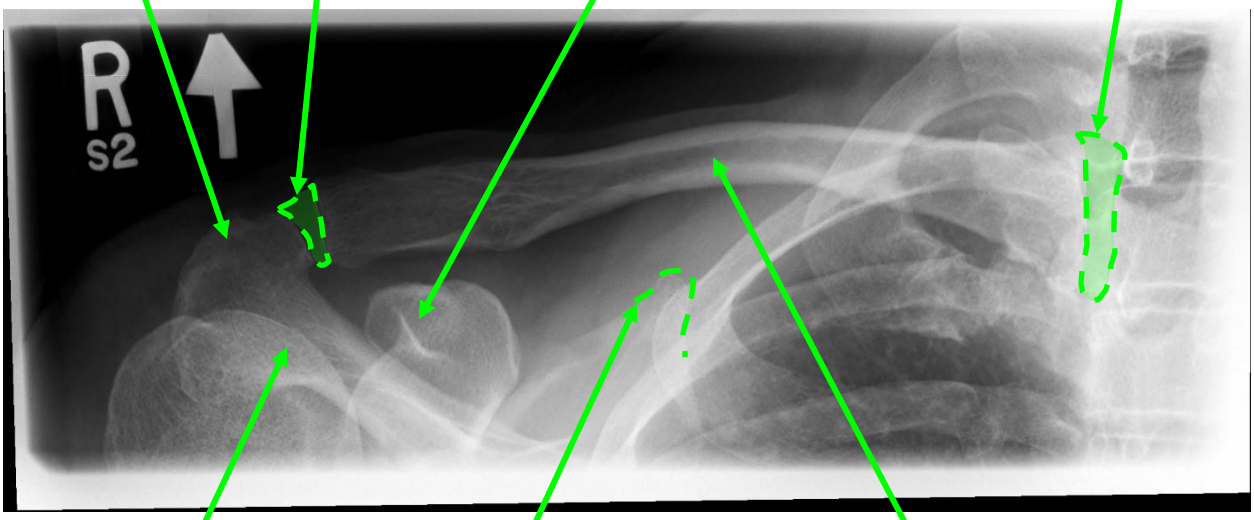


Copyright © 2020 by Elsevier Inc. All rights reserved.

McQuillen Martensen 5th Ed. pg. 266 Fig. 5.30

9. Match the anatomy listed to the anatomy seen in the radiograph:

b. Acromion
a. AC joint
c. Coracoid process
d. SC joint



SAIT imaging library

f. Humeral head
e. Superior angle of scapula
g. Body of clavicle