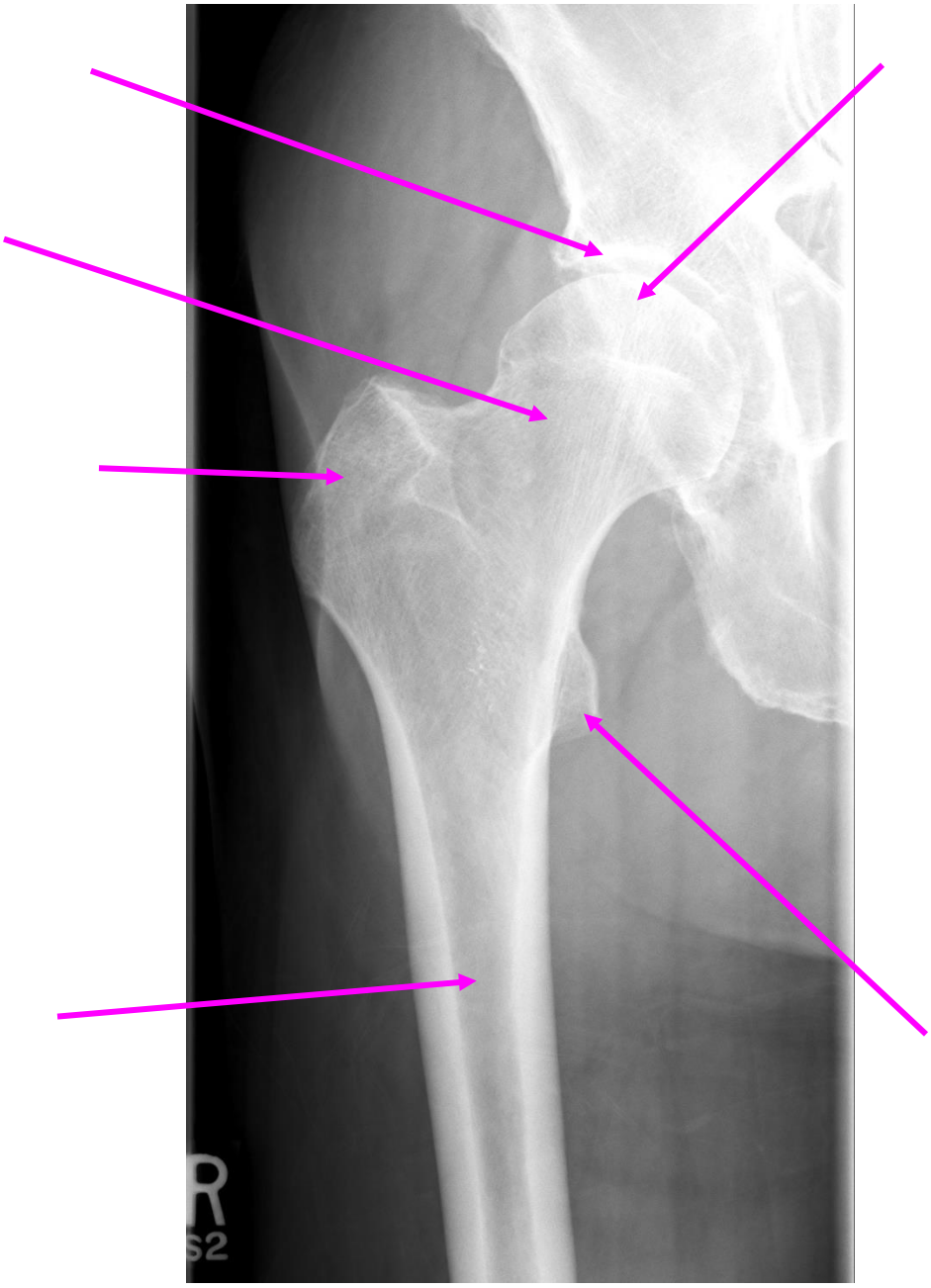
Labelling Questions

Module 9

1. Label the anatomy seen in the radiograph, & identify the projection:



2. Match the anatomy listed to the anatomy seen in the radiograph & identify the projection:

a. Acetabulum

b. Lesser trochanter

c. Femoral neck

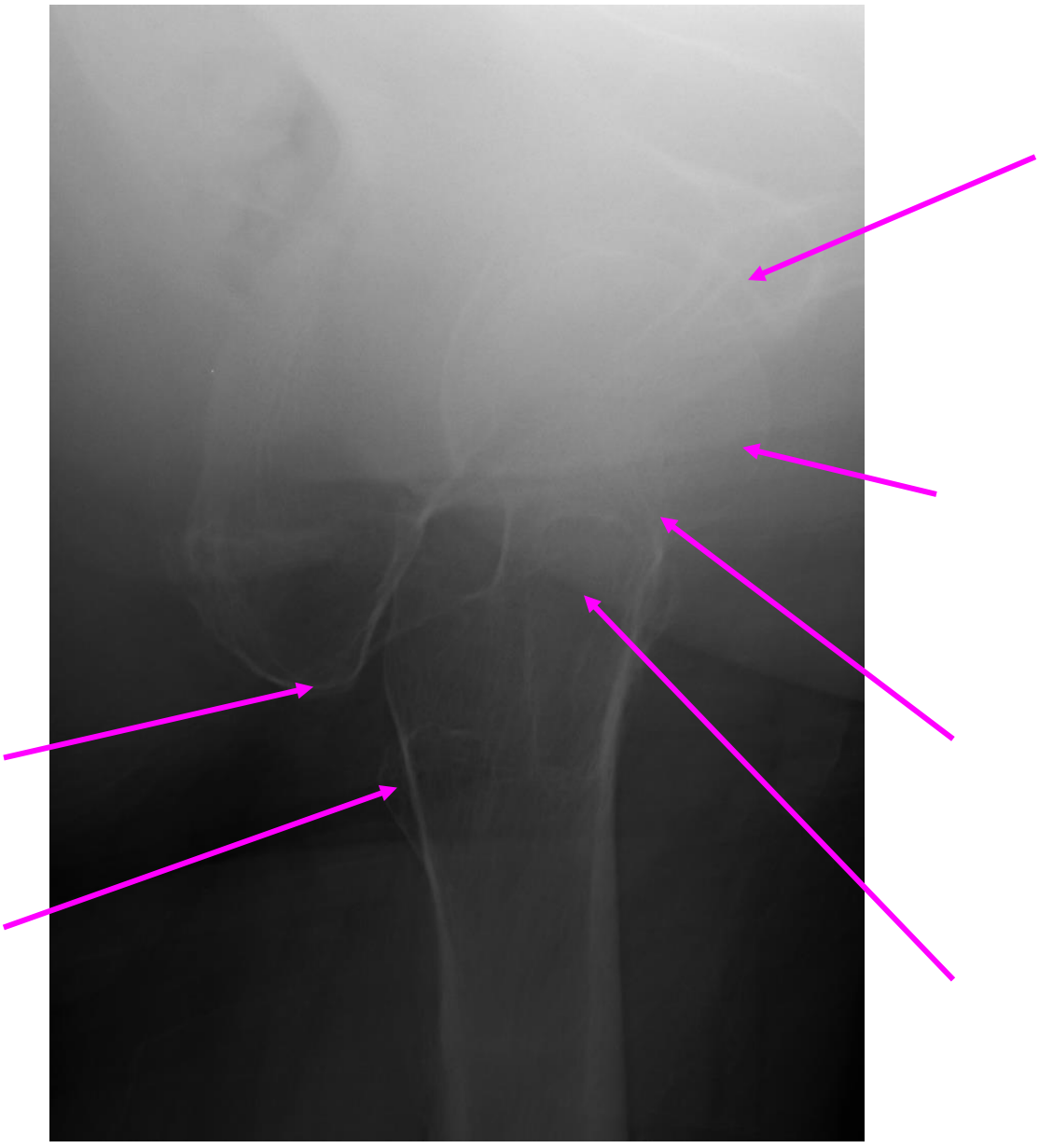
d. Body of femur

e. Ilium of pelvis

f. Greater trochanter



3. Label the anatomy seen in the radiograph & identify the projection:



4. Match the anatomy listed to the anatomy seen in the radiograph:



a. Left obturator foramen
b. Right ASIS
c. Left PSIS
d. Right acetabulum
e. Right iliac crest
f. Right superior ramus
g. Left fovea capitis
h. Right lesser trochanter
i. Symphysis pubis
j. Right Ischial tuberosity
k. Left greater trochanter
l. Right femoral neck

5. Match the anatomy listed to the anatomy seen in the radiograph:



a. Left ischial tuberosity
b. Left inferior ramus
c. Right acetabulum
d. Symphysis pubis
e. Body of right pubis
f. Left obturator foramen
g. Right iliac crest
h. Right lesser trochanter

6. Label the anatomy seen in the radiograph:

