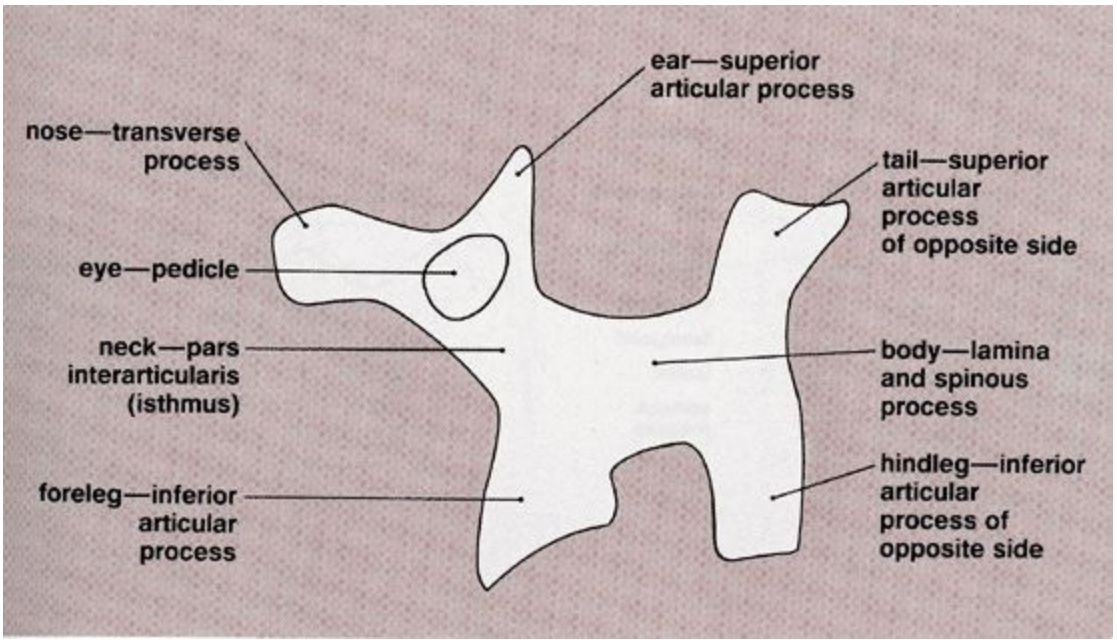
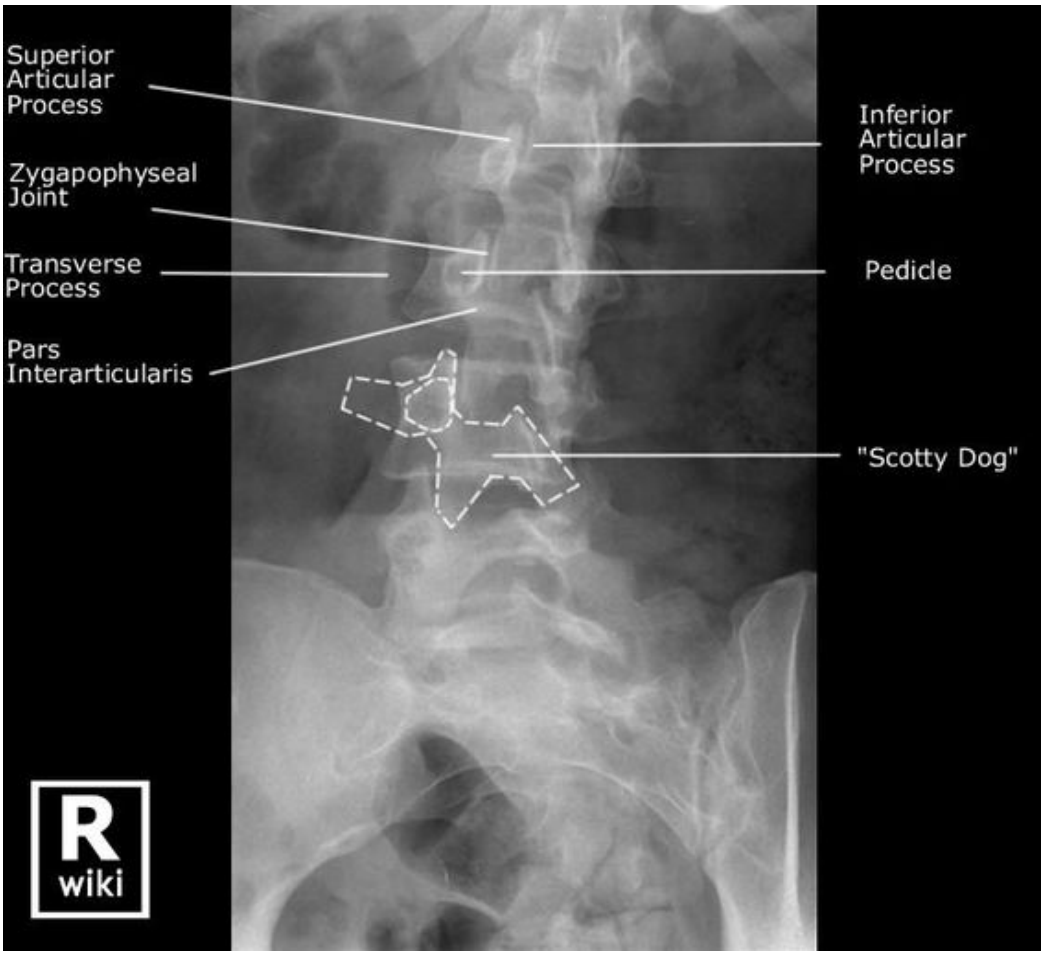
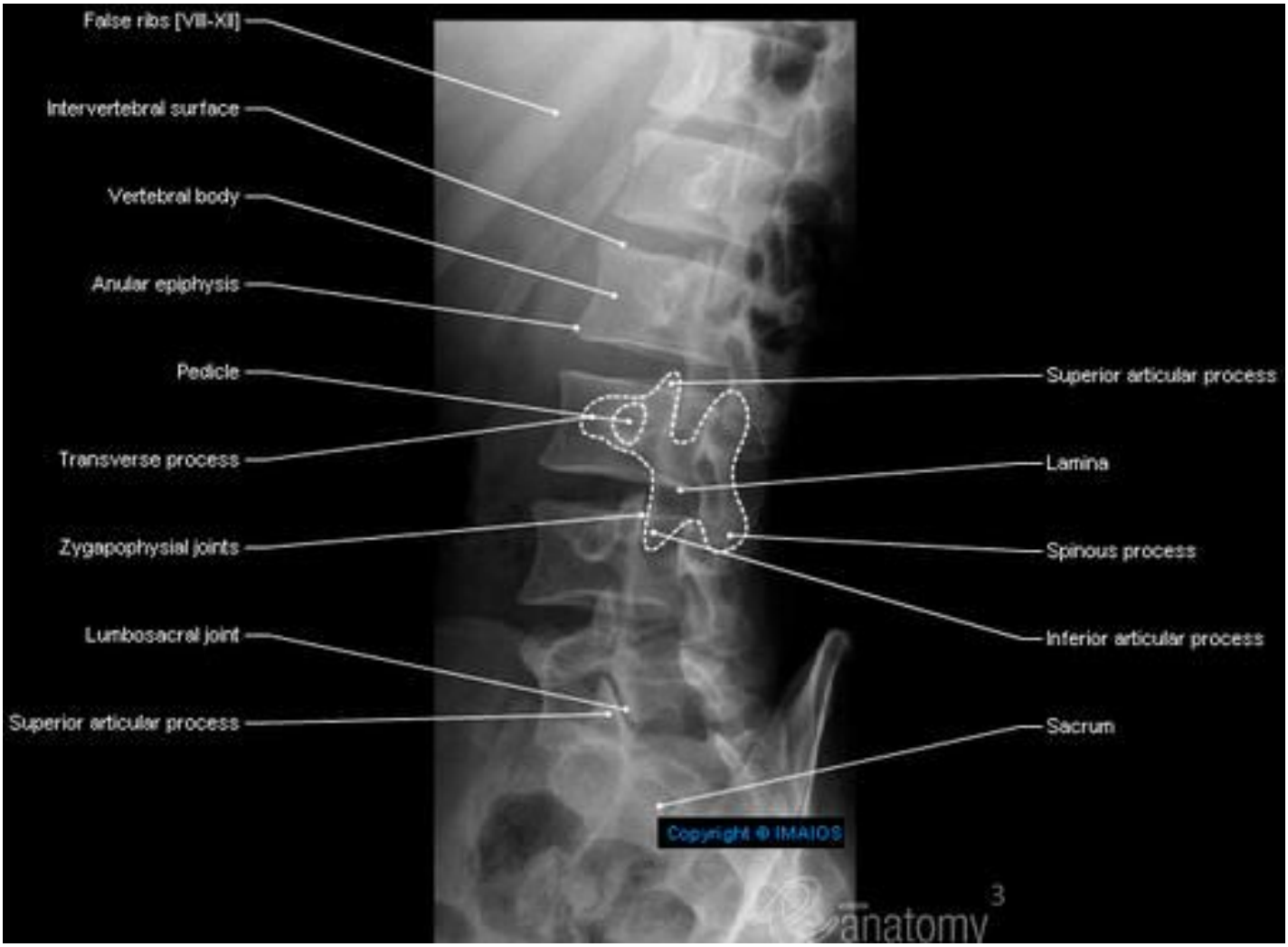

ear—superior articular process
nose—transverse process
tail—superior articular process of opposite side
eye—pedicle
neck—pars interarticularis (isthmus)
body—lamina and spinous process
foreleg—inferior articular process
hindleg—inferior articular process of opposite side


Superior Articular Process
Inferior Articular Process
Zygapophyseal Joint
Transverse Process
Pedicle
Pars Interarticularis
"Scotty Dog"
R
wiki


False ribs [VIII-XII]
Intervertebral surface
Vertebral body
Anular epiphysis
Pedicle
Transverse process
Zygapophysial joints
Lumbosacral joint
Superior articular process
Superior articular process
Lamina
Spinous process
Inferior articular process
Sacrum
Copyright © IMAIOS
anatomy