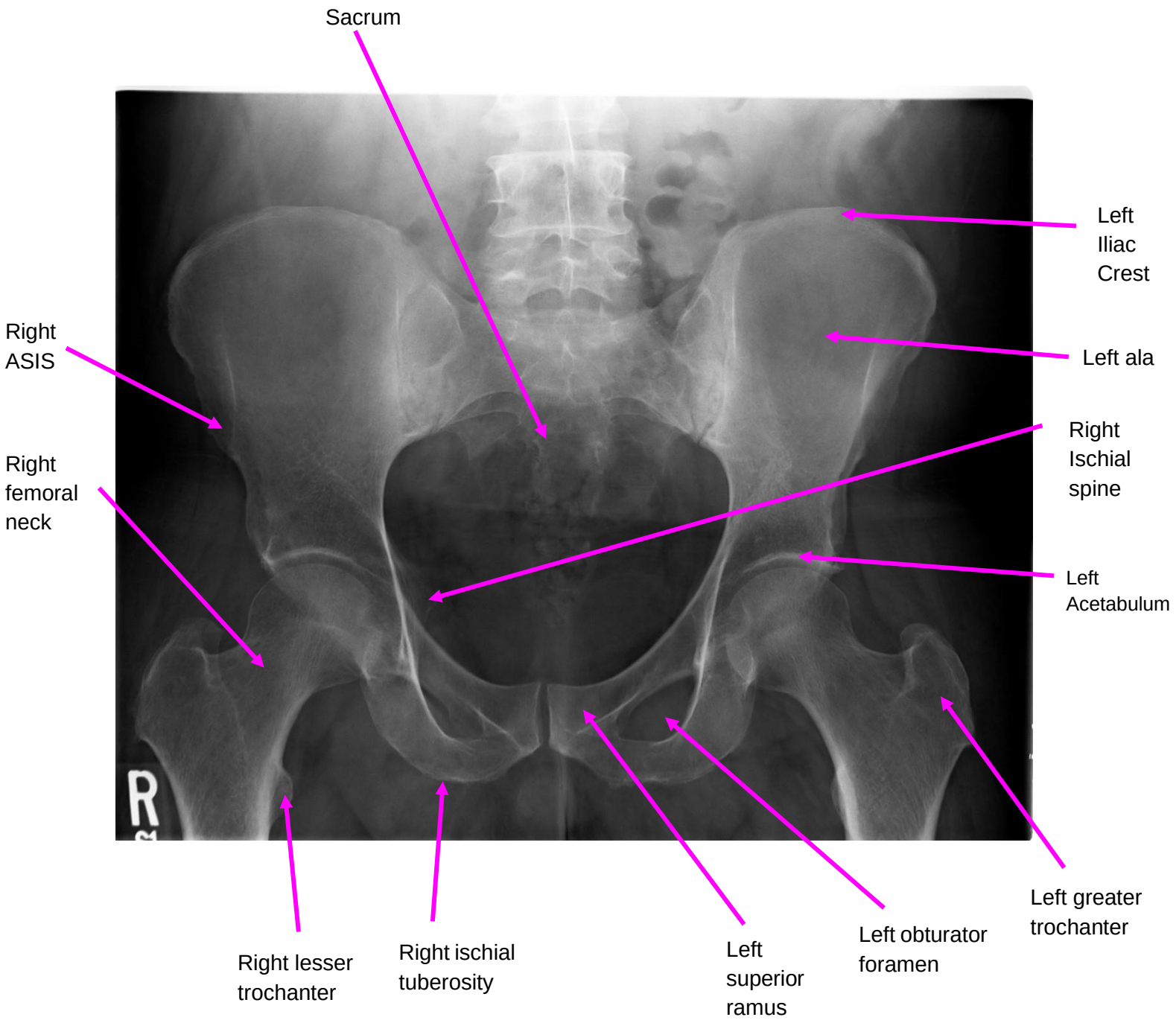
Labelling Questions

Module 12: Review

1. Label the anatomy seen in the radiograph:

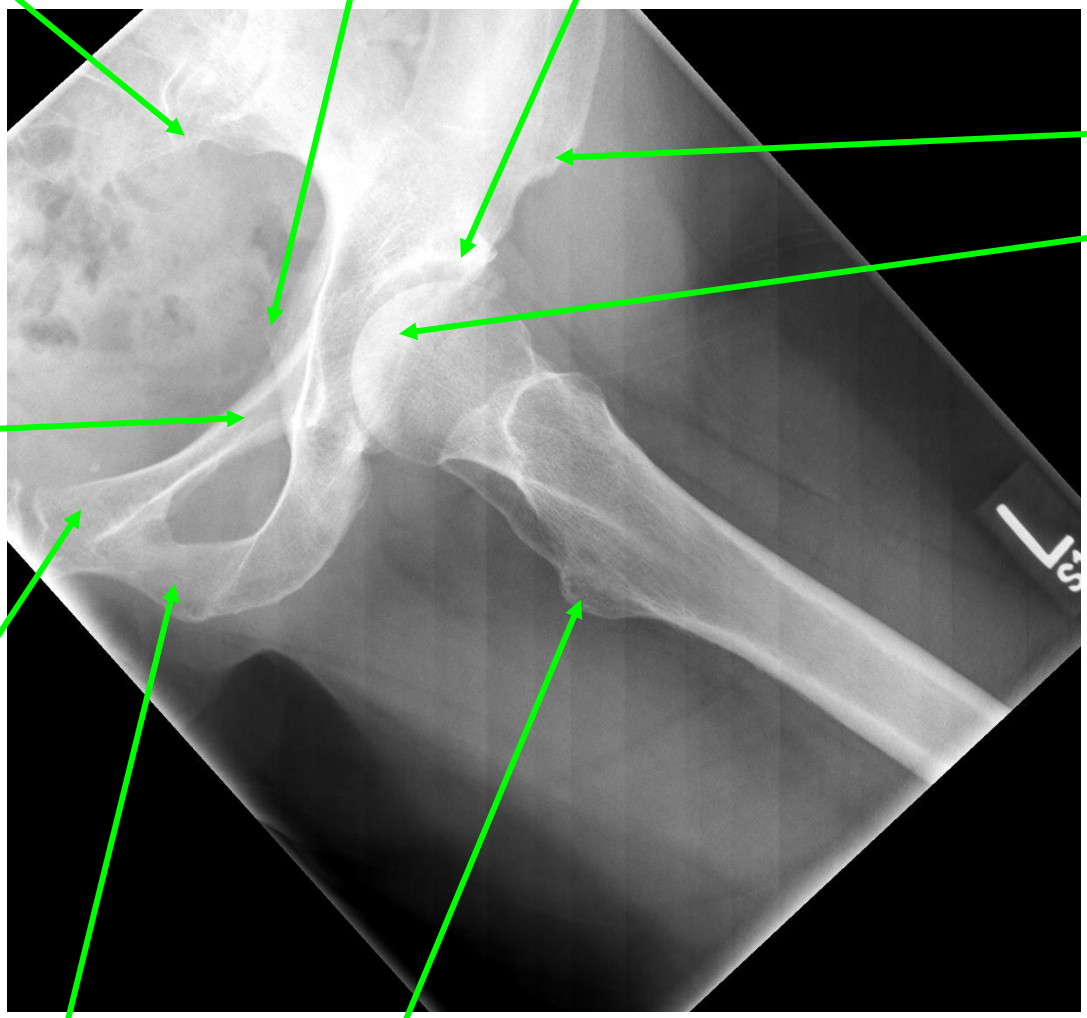


2. Match the anatomy listed to the anatomy seen in the radiograph:

a. Posterior inferior iliac spine

c. Ischial spine

b. Acetabulum



f. ASIS

g. Femoral head

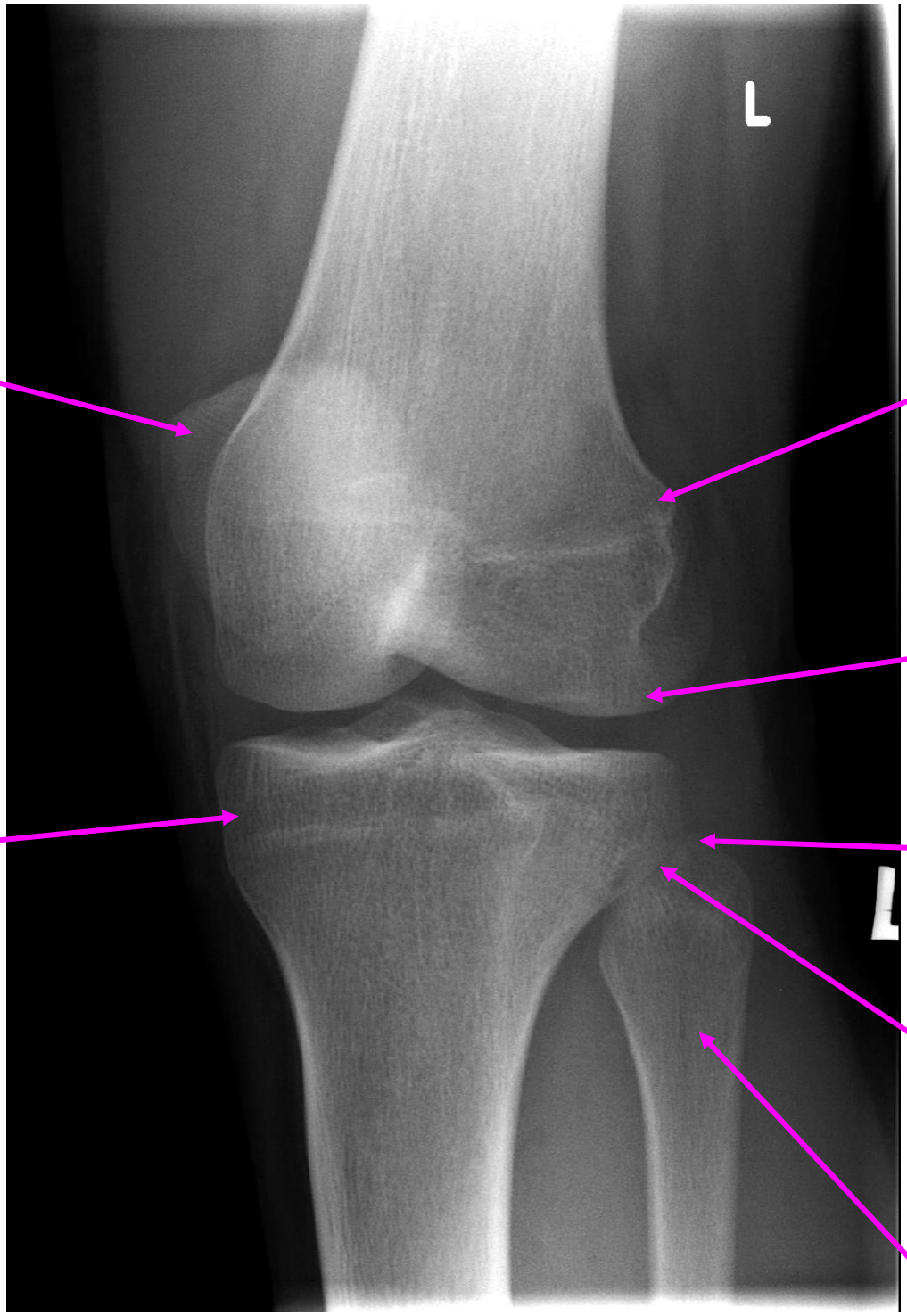
e. Body of pubis

d. Superior ramus

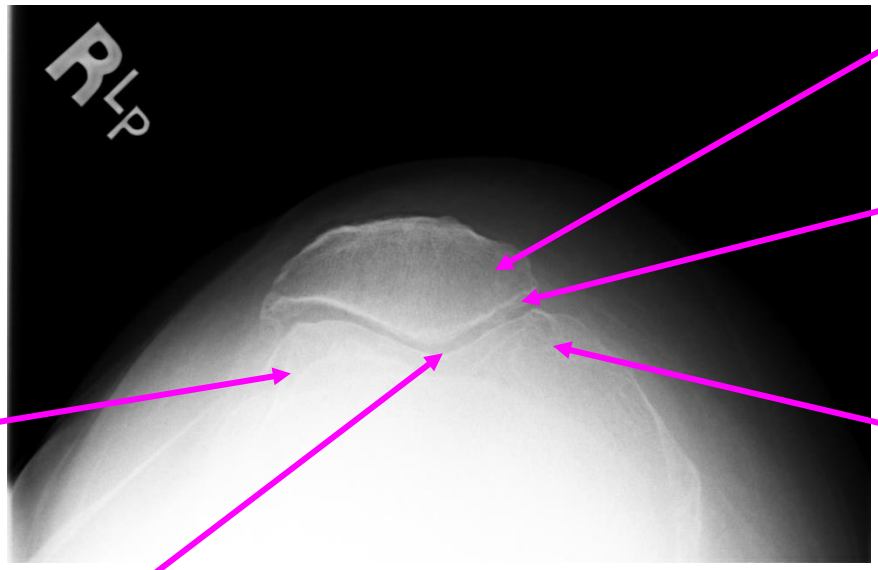
h. Lesser trochanter

i. Inferior ramus

3. Label the anatomy seen in the radiograph:



4. Label the anatomy seen in the radiographs:



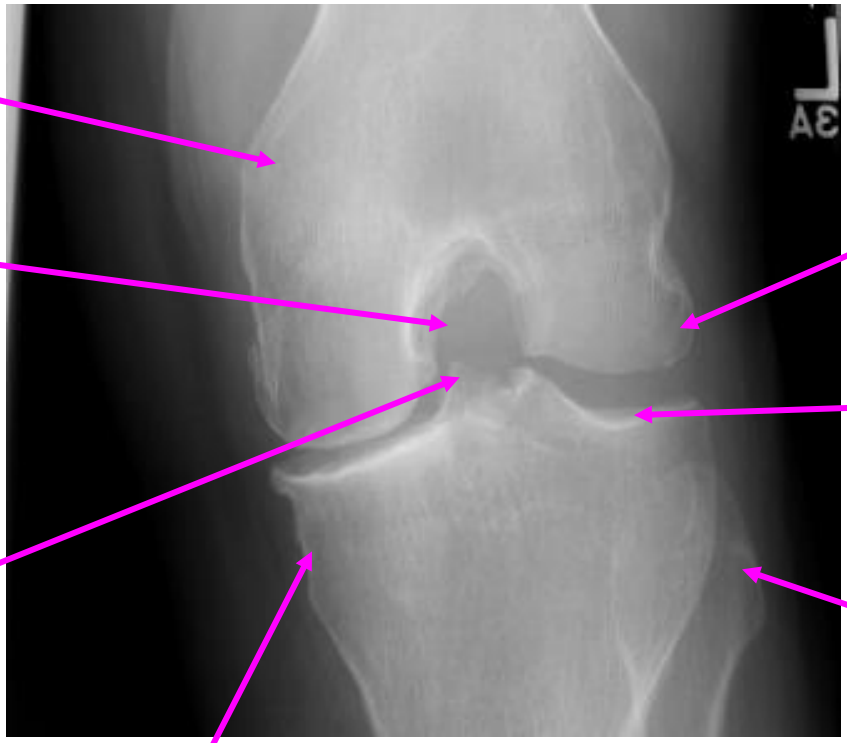
Patella (anterior surface)

Patellofemoral joint

Lateral femoral condyle

Medial femoral condyle

Intercondylar sulcus (trochlear groove)



Medial femoral epicondyle

Lateral femoral condyle

Intercondylar fossa

Articular facet (tibial plateau)

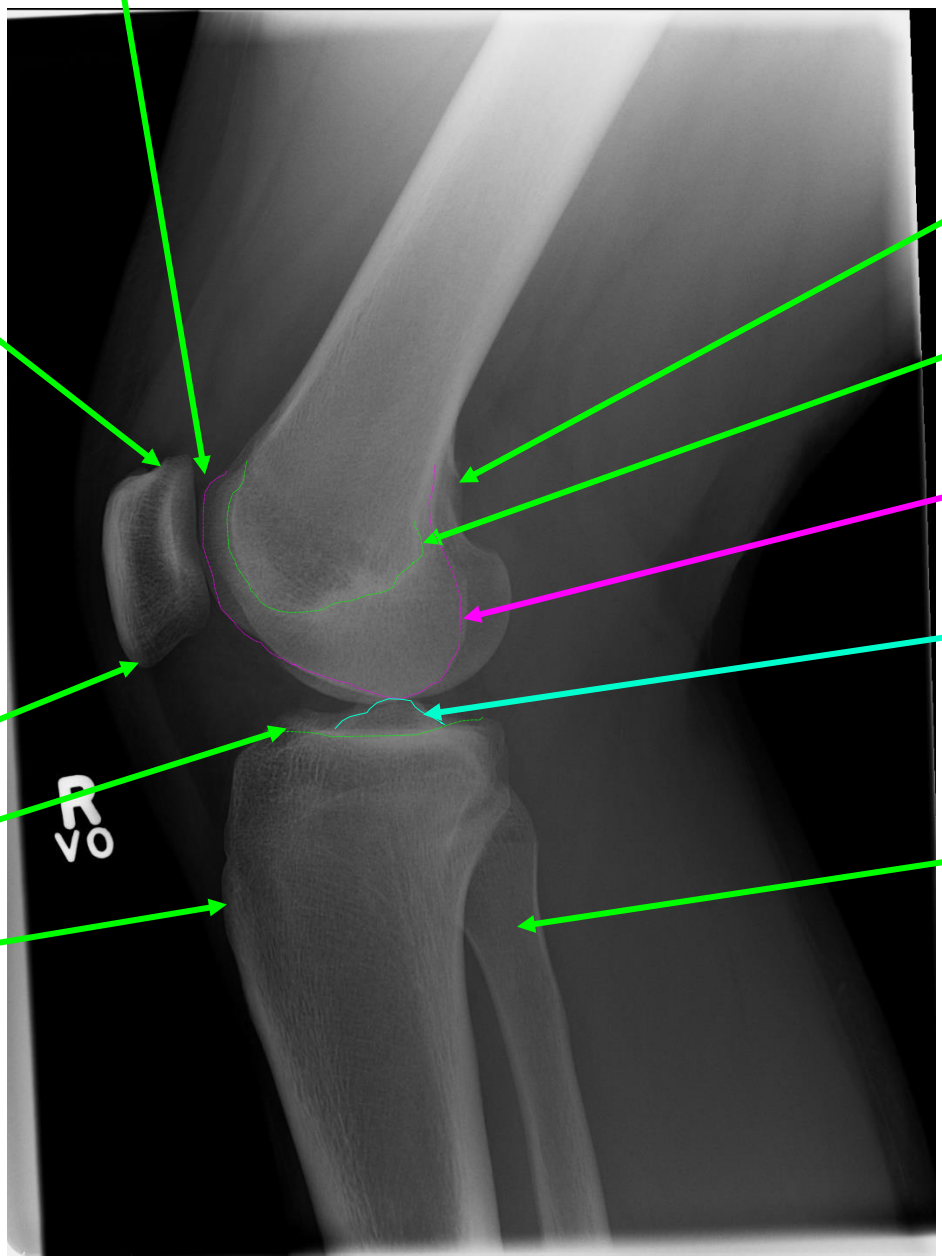
Intercondylar eminence

Fibular head

Medial tibial condyle

5. Match the anatomy listed to the anatomy seen in the radiograph:

a. Patellofemoral joint



j. Adductor tubercle

e. Base of patella

i. Femoral epicondyles

h. Lateral femoral condyle

f. Intercondylar eminence

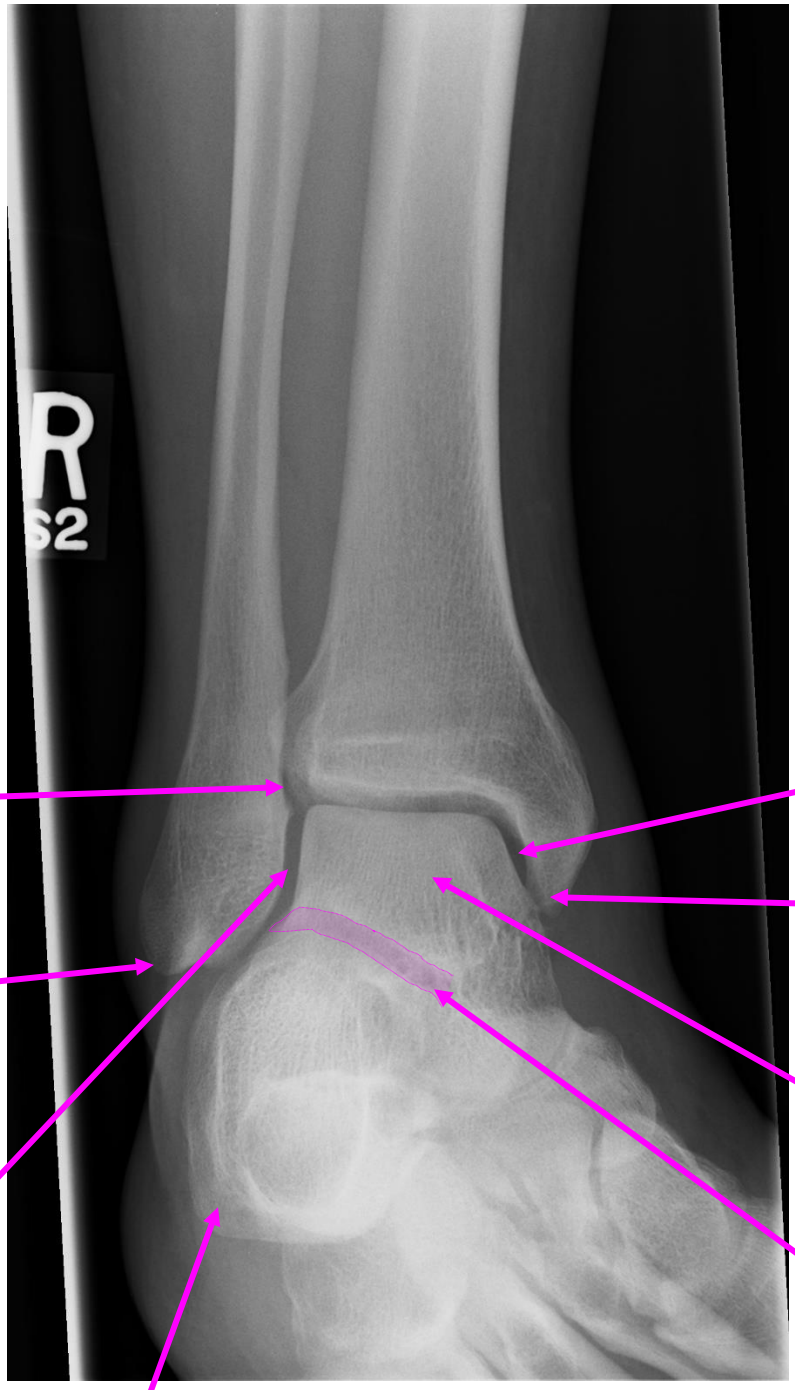
d. Apex of patella

c. Tibial plateau

g. Neck of fibula

b. Tibial tuberosity

6. Label the anatomy seen in the radiograph:



Distal tibiofibular joint

Medial mortise joint

Medial malleolus

Lateral malleolus

Talus

Talocalcaneal (subtalar) joint

Lateral mortise joint

Calcaneus

7. Label the anatomy seen in the radiograph:



Talus

Peroneal trochlea
(trochlear process)

Sustentaculum
tali

Talocalcaneal
(subtalar) joint

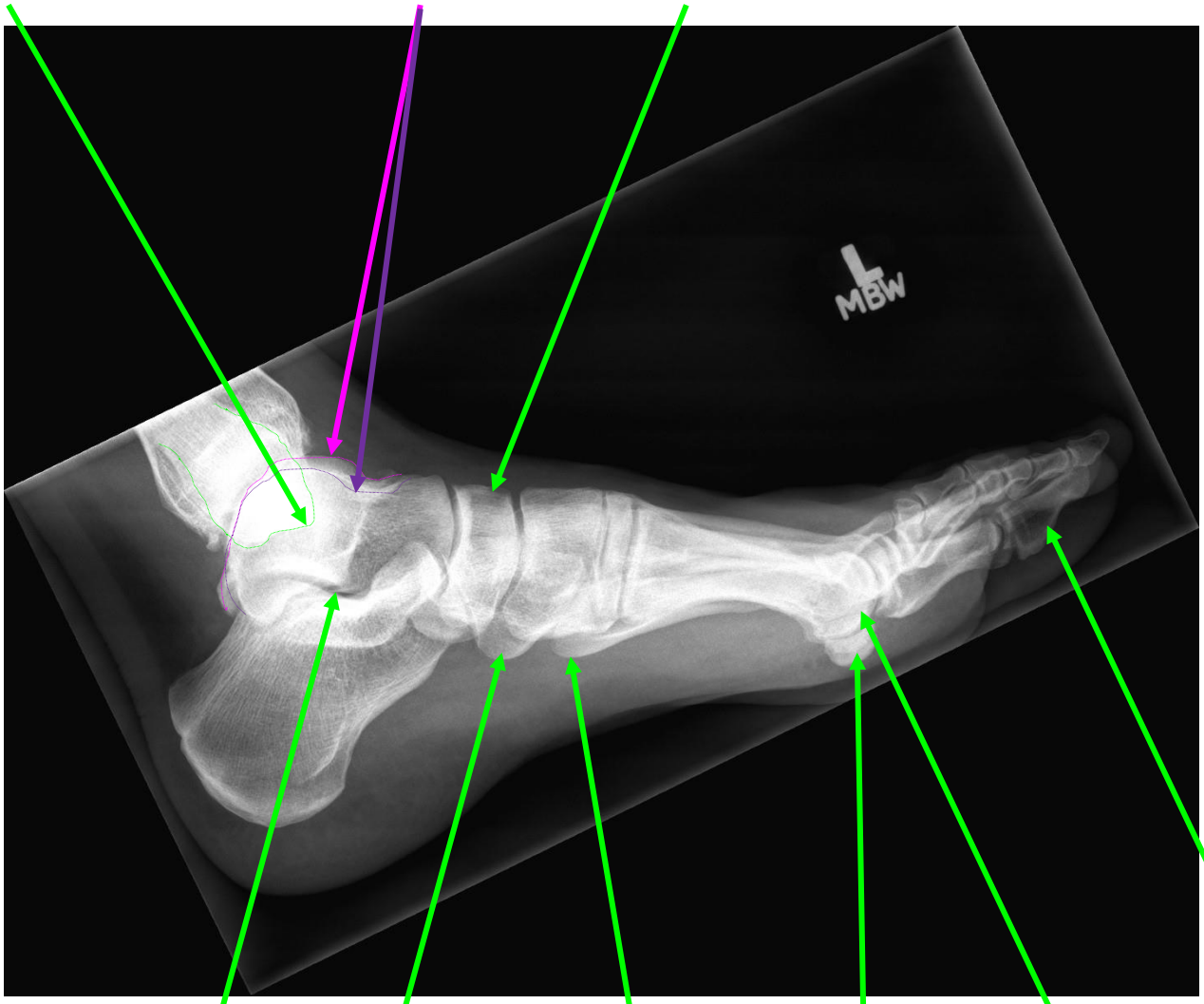
Calcaneal
tuberosity

8. Match the anatomy listed to the anatomy seen in the radiograph:

a. Lateral malleolus

b. Talar domes

c. Navicular



d. Cuboid

e. 1st distal phalanx

f. Metatarsal heads

g. Tuberosity of 5th metatarsal

h. Location of Sinus tarsi ***(*note: best demonstrated on an oblique projection)***

i. Sesamoid

9. Label the anatomy seen in the radiograph:



Head of 3rd distal phalanx

Body of 3rd middle phalanx

Body of 1st proximal phalanx

5th PIP joint

2nd MTP joint

Head of 4th metatarsal

Fibular sesamoid

1st TMT joint

Tuberosity of 5th metatarsal

Lateral (3rd) cuneiform

Cuboid

Navicular

Calcaneocuboid joint

Body of fibula