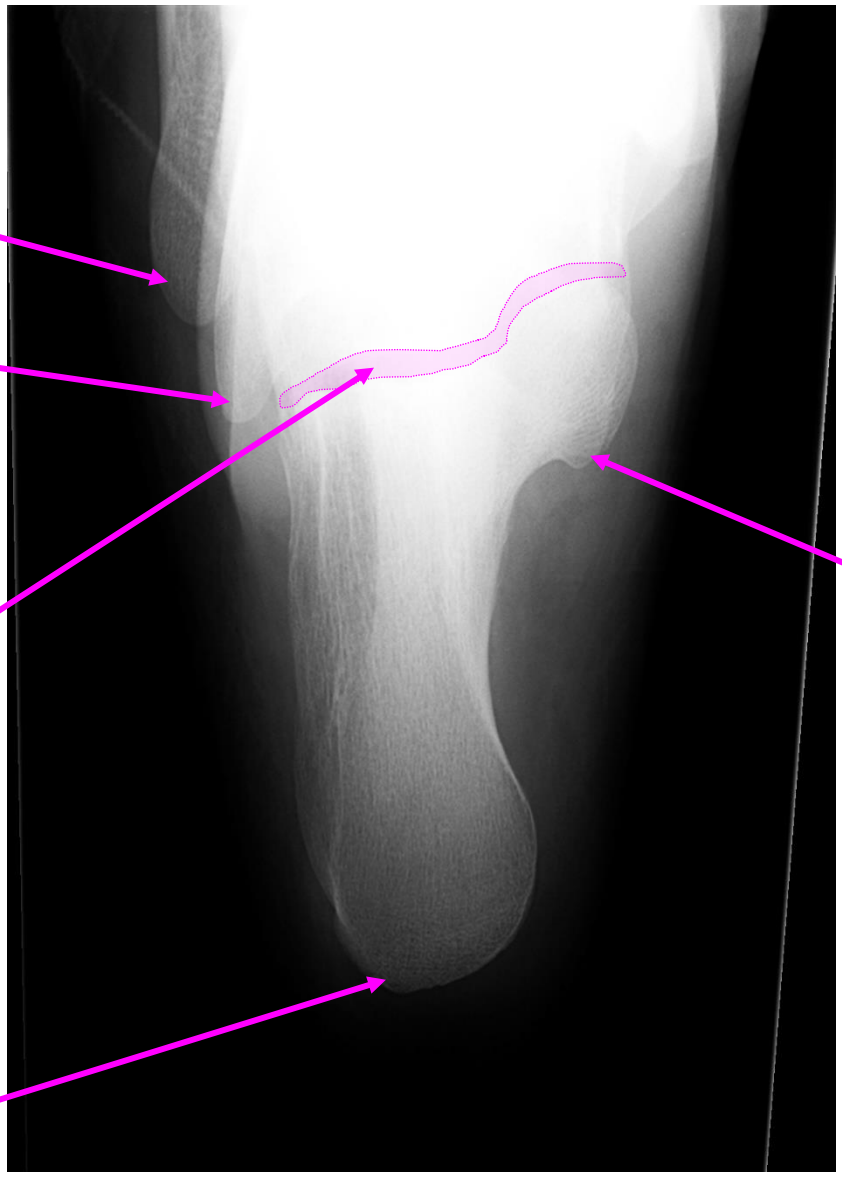
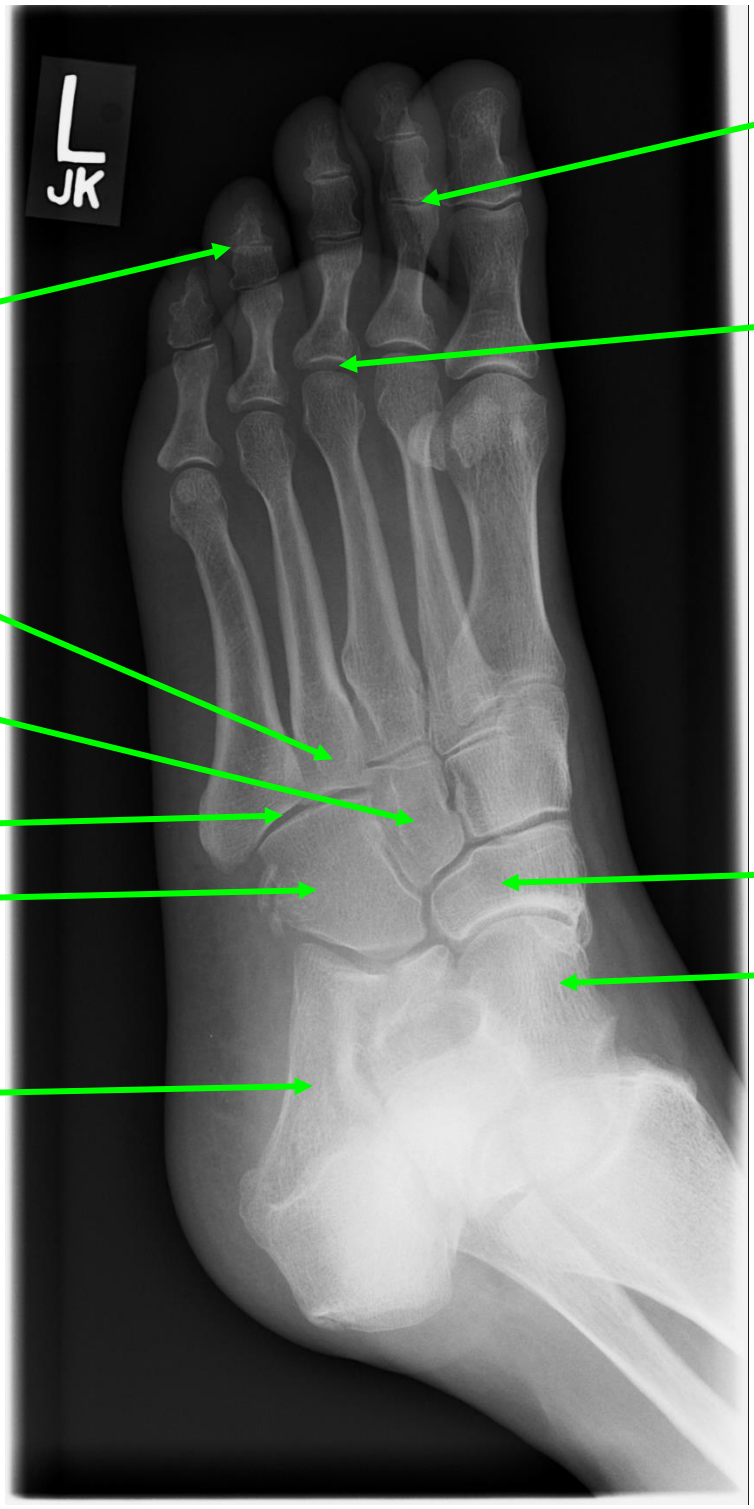
Labelling Questions

Module 11

1. Label the anatomy seen in the radiograph:



2. Match the anatomy listed to the anatomy seen in the radiograph:



d. 2nd PIP joint

e. 4th DIP joint

f. 3rd MTP joint

b. Base of 4th metatarsal

a. Lateral cuneiform

c. 5th TMT joint

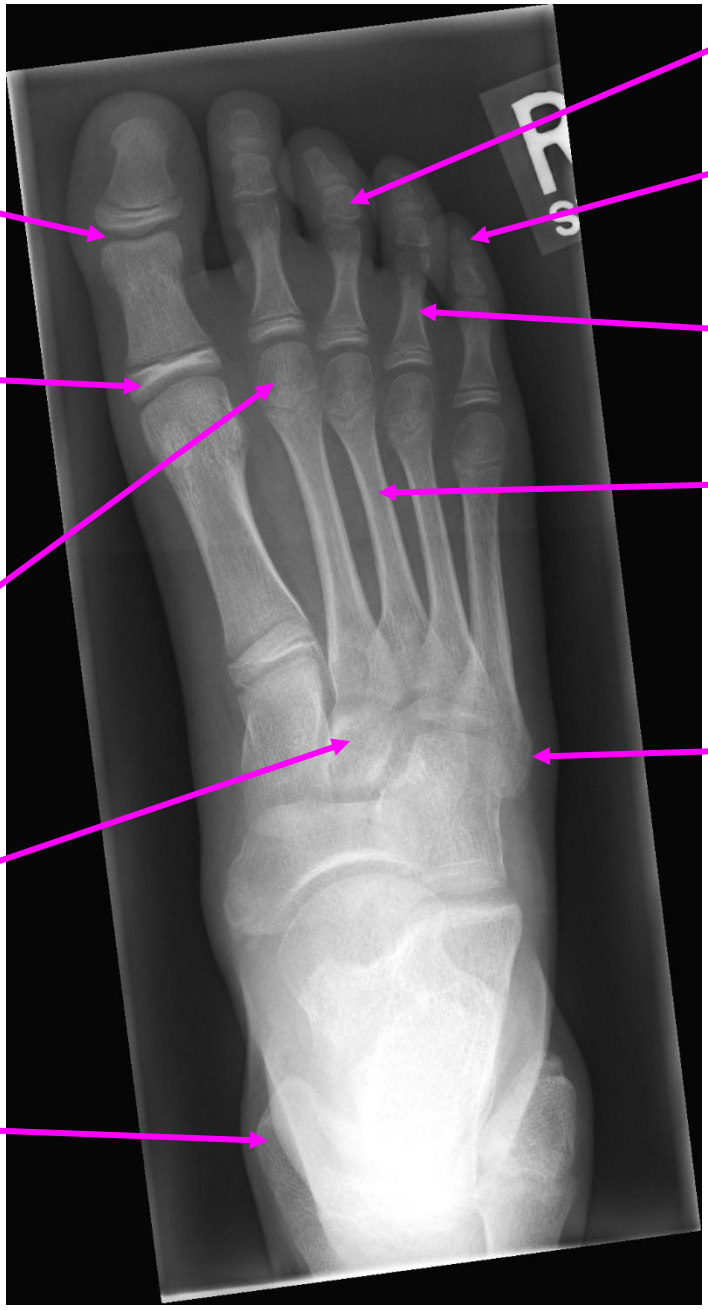
h. Navicular

i. Cuboid

g. Talus

j. Calcaneus

3. Label the anatomy seen in the radiograph:



4. Label the anatomy seen in the radiograph:

