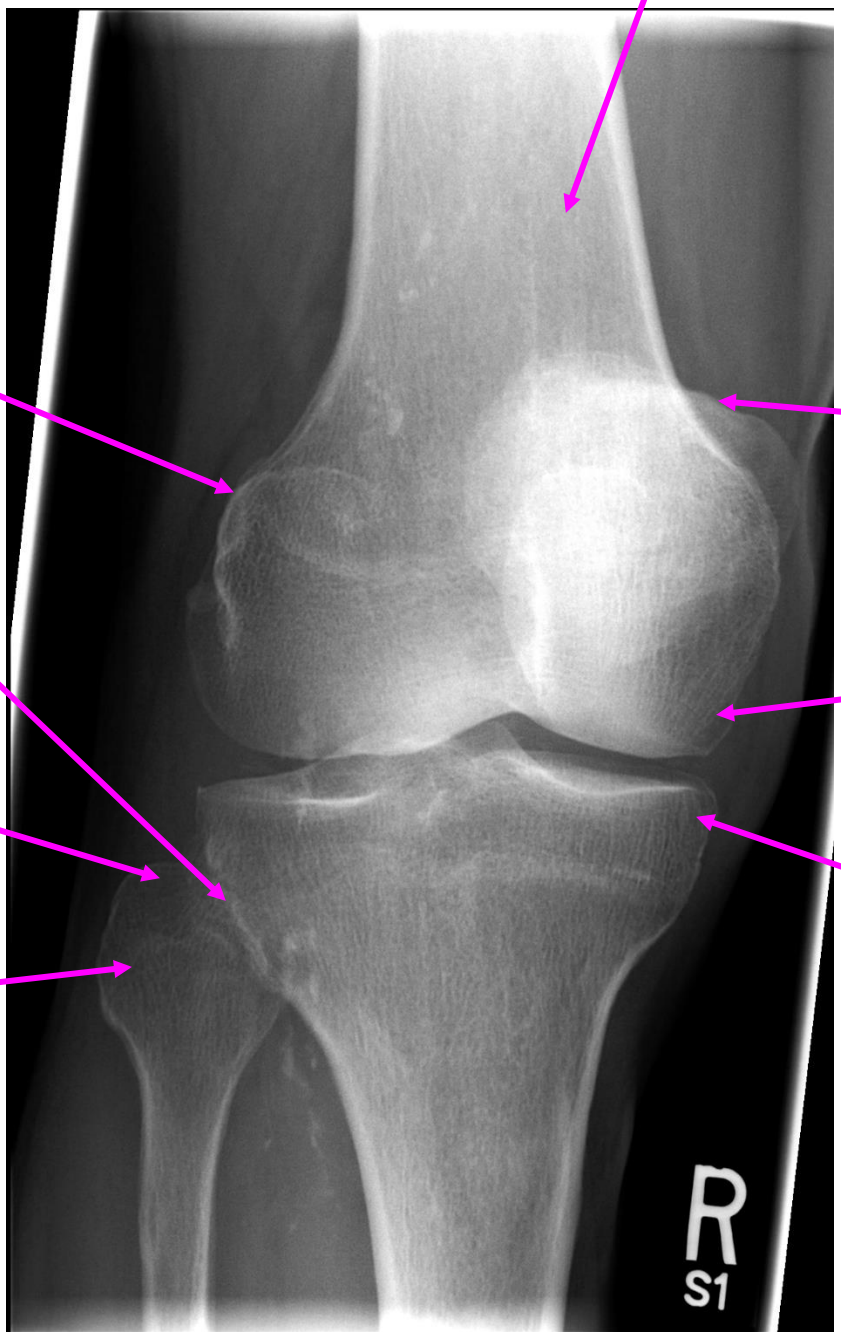
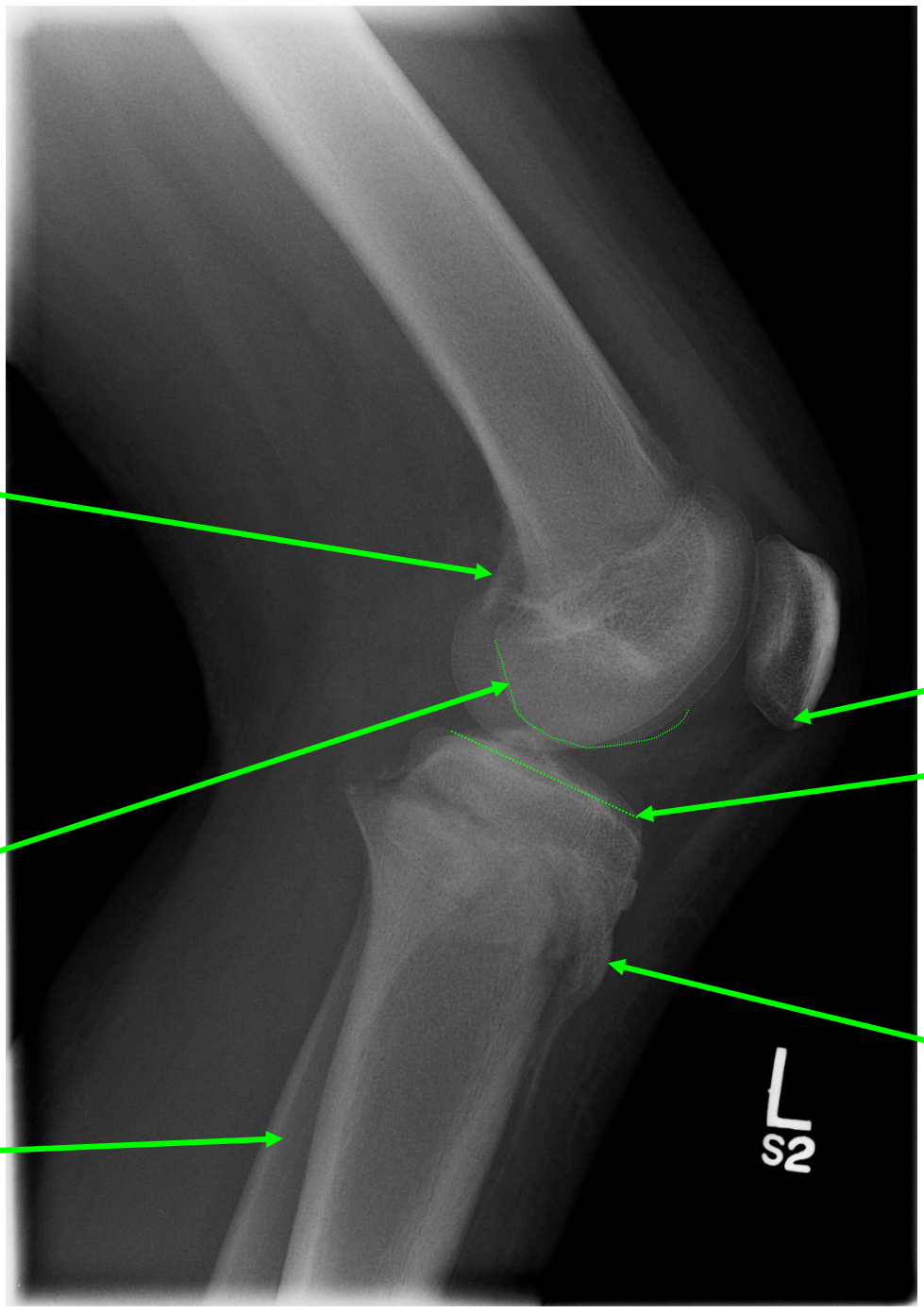
Labelling Questions

Module 9

1. Label the anatomy seen in the radiograph:



2. Match the anatomy listed to the anatomy seen in the radiograph:



SAIT imaging library

e. Adductor tubercle

a. Apex of patella

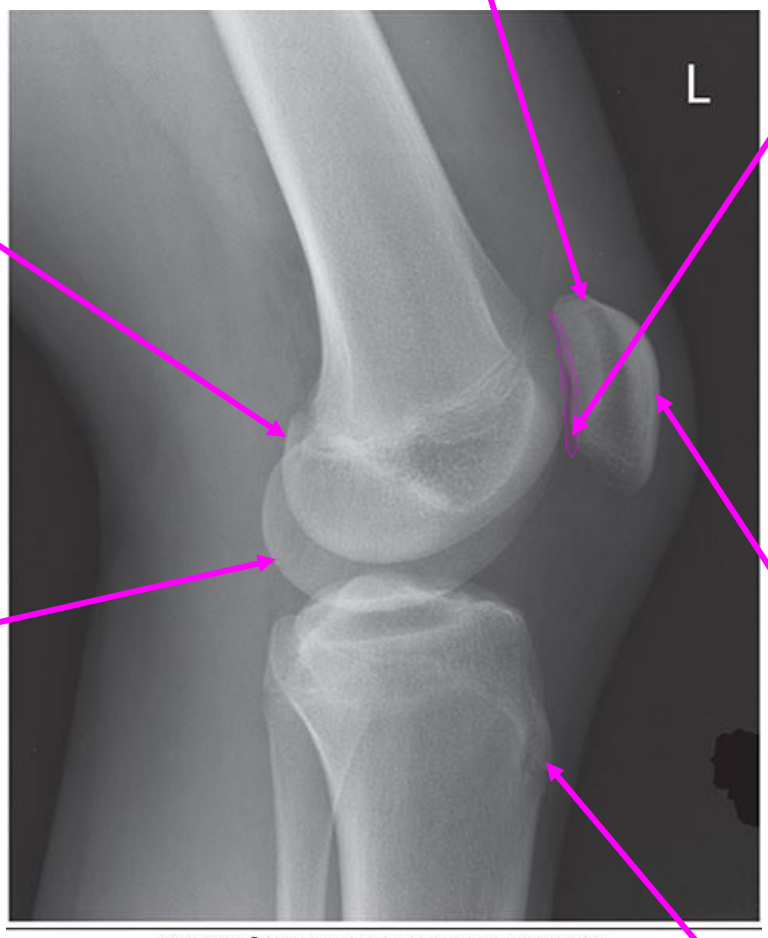
b. Tibial plateau

f. Lateral femoral condyle

d. Tibial tuberosity

c. Body of fibula

3. Label the anatomy seen in the radiograph:



Base of patella

Patellofemoral joint

Lateral femoral condyle

Medial femoral condyle

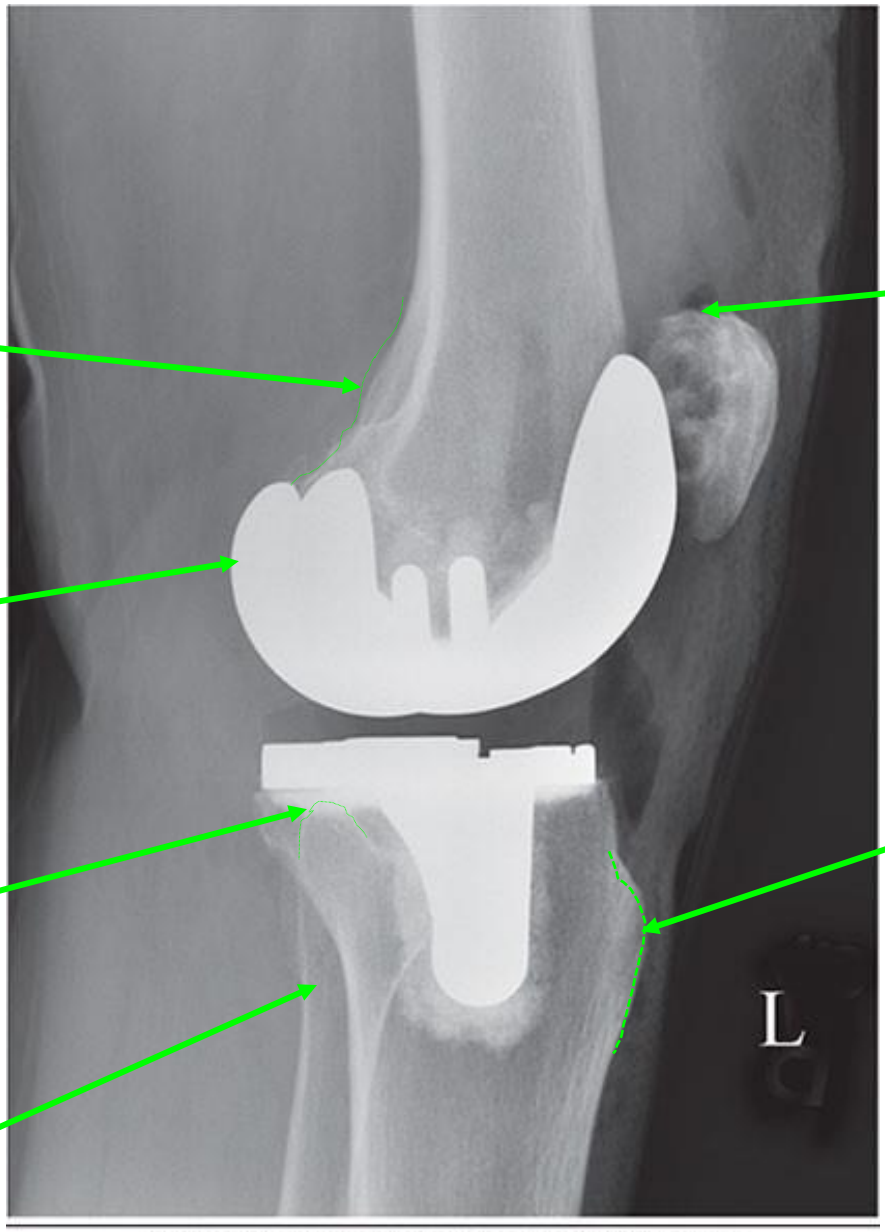
Anterior surface of patella

Tibial tuberosity

Copyright © 2020 by Elsevier Inc. All rights reserved.

McQuillen Martensen 5th Ed. pg. 383 Fig. 6.181

4. Match the anatomy listed to the anatomy seen in the radiograph:



Copyright © 2020 by Elsevier Inc. All rights reserved.

McQuillen Martensen 5th Ed. pg. 387 Fig. 6.193